บทบาทของการตรวจเอกซเรย์คอมพิวเตอร์สมองร่วมกับการฉีด สารทึบรังสีเข้าหลอดเลือดดำ ในการวางแผนการรักษาผู้ป่วย ในกลุ่มที่มีอาการผิดปกติเฉียบพลันของระบบประสาท เนื่องจากสภาวะผิดปกติของหลอดเลือด

สุกัลยา เลิศล้ำ

วิทยานิพนธ์นี้เป็นส่วนหนึ่งของการศึกษาตามหลักสูตรปริญญาวิทยาศาสตรมหาบัณฑิต สาขาวิชาการพัฒนาสุขภาพ คณะแพทยศาสตร์ จุฬาลงกรณ์มหาวิทยาลัย ปีการศึกษา 2545 ISBN 974-17-1521-8 ลิขสิทธิ์ของจุฬาลงกรณ์มหาวิทยาลัย

# ROLE OF CONTRAST ENHANCED CRANIAL CT SCAN ON THE MANAGEMENT OF PATIENTS WITH CLINICAL DIAGNOSIS

**OF STROKE** 

Miss. Sukalaya Lerdlum

# สถาบนวิทยบริการ

A Thesis Submitted in Partial Fulfillment of the Requirements for the Degree of Master of Science in Health Development

> Faculty of Medicine Chulalongkorn University Academic year 2002 ISBN 974-17-1521-8

Title	:	Role of contrast enhanced cranial CT scan on the management of patients with
		clinical diagnosis of stroke.
Ву	f	Sukalaya Lerdlum
Field of study	:	Health Development
Thesis Advisor	÷	Professor Pirom Kamol-ratanakul, M.D., M.Sc.
Thesis Co-advisor	:	Associated Professor Somjai Wangsuphachart, M.D., M.Sc.

Accepted by the Faculty of Medicine, Chulalongkorn University in partial fulfillment of requirement for Master's Degree

P. Kam 3 Dean of Faculty of Medicine

(Professor Pirom Kamol-ratanakul, M.D., M.Sc.)

Thesis Committee:

7 Phalmes /er .....Chairman

(Professor Kammant Phanthumchinda, M.D., M.Sc)

Kan ......Thesis Advisor

(Professor Pirom Kamol-ratanakul, M.D., M.Sc.)

Sonjai Wangaphacher Thesis Co-advisor

(Associate Professor Somjai Wangsuphachart, M.D., M.Sc)

forrat Intracharit Member

(Assistant Professor Somrat Lertmaharit, M.Med.Stat)

สุกัลยา เลิศล้ำ : บทบาทของการตรวจเอกซเรย์คอมพิวเตอร์สมองร่วมกับการจึคสารทึบรังสีเข้า หลอดเลือดคำ ในการวางแผนการรักษาผู้ป่วยในกลุ่มที่มีอาการผิดปกติเฉียบพลันของระบบ ประสาท เนื่องจากสภาวะผิดปกติของหลอดเลือด (Role of contrast enhanced cranial CT scan on the management of patients with clinical diagnosis of stroke) อาจารย์ที่ปรึกษา : ศาสตราจารย์นายแพทย์ภิรมย์ กมลรัตนกุล, อาจารย์ที่ปรึกษาร่วม : รองศาสตราจารย์แพทย์ หญิงสมใจ หวังศุภชาติ, 80 หน้า ISBN 974-17-1521-8

วัตถุประสงค์ : เพื่อศึกษาผลของการตรวจเอกชเรย์กอมพิวเตอร์ (CT) ที่มีการจึดสารทึบรังสีเข้า หลอดเลือดดำร่วมด้วยต่อการวางแผนการรักษาผู้ป่วยที่มีอาการผิดปกติของระบบประสาทอย่างเฉียบพลัน ที่ได้รับการวินิจจัยเบื้องดันว่ามีสาเหตุเนื่องจากสภาวะที่สมองขาดเลือด

รูปแบบการวิจัย : การวิจัยโดยการสังเกตเชิงพรรณนา

สถานที่ทำการวิจัย : โรงพยาบาลจุฬาลงกรณ์ สภากาชาดไทย

ประชากรที่ศึกษา : ผู้ป่วยอาขุมากกว่า 45 ปี จำนวน 257 ราย ที่มีอาการผิดปกติทางระบบ ประสาทอย่างเฉียบพลัน ที่แพทย์ให้การวินิจฉัยเบื้องด้นว่ามีสาเหตุมาจากสมองขาดเลือดไปเลี้ยงและแพทย์ ส่งตรวจเอกซเรย์ลอมพิวเตอร์ของสมองเพื่อวางแผนการรักษา

วิธีการศึกษา : ผู้ป่วยได้รับการตรวจ CT โดยเซ็นใบขินขอมรับการตรวจวินิจฉัย แพทย์ประจำ บ้านสาขารังสีวิทยาเป็นผู้ประเมินผล CT แพทย์ผู้ส่งตรวจจะวางแผนการรักษาผู้ป่วยเมื่อทราบผล CT โดย จะมีการตรวจ CT เพิ่มเติมหลังจากจีดสารทึบรังสีเข้าหลอดเลือดดำ ในกรณีที่แพทย์กิดว่าจำเป็นต่อการวาง แผนการรักษา

การวัดผล : สัดส่วนของผู้ป่วยที่ผลการตรวจ CT ซึ่งมีการฉีดสารที่บรังสีเข้าหลอดเลือดดำร่วม ด้วยที่ มีผลในการเปลี่ยนแปลงแผนการรักษาจากภาวะสมองขาดเลือดใปเลี้ยง รวมทั้งการวิเคราะห์ต้นทุน-ประสิทธิผลของการตรวจวินิจฉัยที่มีผลต่อการวางแผนการรักษา

ผลการวิจัย : จากจำนวนผู้ป่วยทั้งหมดที่แพทย์ส่งตรวจ CT 257 ราย มีการลึดสารทึบรังสีร่วมด้วย 52 ราย (20.2%) มีเพียง 5 ราย ที่ผลการตรวจดังกล่าวมีผลเปลี่ยนแปลงการวางแผนการรักษาจากภาวะที่มี การอุดต้นของหลอดเลือด หรือภาวะเลือดออกจากความดันไลหิตสูงเป็นการรักษาแบบอื่น จากการ วิเกราะห์ดั้นทุน-ประสิทธิผลพบว่า ด้องมีการใช้เงิน 29,000 บาท ต่อ 1 รายที่มีการเปลี่ยนแปลงการรักษา นอกจากนี้ในกรณีที่มีการใช้สารที่บรังสีชนิด nonionic แทนสารที่บรังสีชนิด ionic จะมีถ่าด้นทุน-ประสิทธิ ผลเป็น 31,500 บาท

สรุป : ในการวางแผนการรักมาผู้ป่วยในกลุ่มอายุเกิน 45 ปี ที่ได้รับการวินิจฉัยเบื้องดันว่ามี อาการผิดปกติเฉียบพลันของระบบประสาทจากภาวะเลือดไปเลี้ยงสมองไม่เพียงพอ เนื่องจากภาวะหลอด เลือดอุดดันหรือมีเลือดออกในสมองจากผลของกวามดันโลหิดสูง ส่วนใหญ่ของผู้ป่วยสามารถใช้เพียงผล การตรวจเอกซเรย์คอมพิวเตอร์ที่ไม่จำเป็นต้องฉีดสารทีบรังสีเข้าหลอดเลือดคำ ที่แสดงลักษณะความผิด ปกติของสมองที่เกิดจากการอุดดันของหลอดเลือดในดำแหน่งที่เฉพาะเจาะจง, การอุดดันของหลอดเลือด ขนาดเล็ก, การมีเลือดออกในสมองในตำแหน่งเฉพาะเจาะจงจากภาวะความดันโลหิตสูง หรือไม่พบความ ผิดปกติจากการตรวจ CT ช่วยวางแผนในการรักษาได้ถ้าแพทย์ผู้ทำการตรวจรักษาผู้ป่วย และรังสึแพทย์มี หลักเกณฑ์การวินิจฉัยที่แม่นยำและมีประสบการณ์เพียงพอ

หลักสูตร การพัฒนาสุขภาพ สาขาวิชา การพัฒนาสุขภาพ ปีการศึกษา 2545

ถายมือชื่อนีสิต. ลายชื่ออาจารย์ที่ปรึกษา ลายมือชื่ออาจารย์ที่ปรึกษาร่วม..

#### ##4275394030: MAJOR HEALTH DEVELOPMENT

KEYWORD: STROKE, CONTRAST ENHANCED COMPUTED TOMOGRAPHY, CECT

SUKALAYA LERDLUM, M.D. : ROLE OF CONTRAST ENHANCED CRANIAL CT SCAN ON THE MANAGEMENT OF PATIENTS WITH CLINICAL DIAGNOSIS OF STROKE) THESIS ADVISOR PROF. PIROM KAMOL-RATANAKUL M.D., M.Sc. THESIS CO-ADVISOR ASSOC. PROF. SOMJAI WANGSUPHACHART, M.D., M.Sc.

Objectives : To identify the therapeutic impact of contrast enhanced computed

tomography (CECT) that the treatment plan made by clinicians are altered as a result of application of CECT in patient with clinical diagnosis of stroke.

Design : Observational prospective descriptive study

Setting : King Chulalongkorn Memorial Hospital

**Participants :** Two hundreds and fifty seven adult patients, age more than 45 years old with clinical diagnosis of stroke who need CT scan for treatment plan were enrolled in this study.

Methods : CT scans were performed with informed consent and interpreted by radiology residents. The treatments were planned by clinicians after CT result. Additional CECT were performed only in cases that clinicians request with various reasons.

Outcome measures : Main outcome was proportion of cases which required CECT that change treatment plan from stroke to others and cost effectiveness analysis was evaluated.

**Results**: In 257 cases of the patients with clinical diagnosis of stroke who need CT for treatment planning additional CECT were requested in 52 cases (20.2%). Only 5 cases that treatment plan were changed from ischemic stroke and hypertensive bleeding. By using cost effectiveness analysis the cost effectiveness ratio is about 29,000 Baht. By using sensitivity analysis, the cost effectiveness ratio of CECT will increase up to 31,500 Baht if nonionic contrast media is used instead of ionic contrast media.

**Conclusion :** Only nonenhanced CT scan should be enough for treatment plan in neurologic condition of stroke in aging (more than 45 years old) if normal CT scan, typical patterns of ischemic stroke or hypertensive bleeding are demonstrated. However, experience in using criteria of clinical diagnosis and experience in CT interpretation are needed.

Department Healt Field of study Healt Academic year 2002

t Health Development dy Health Development year 2002

Student's signature. anke njai Wangaphashet Advisor's signature. Co-advisor's signature.

V

### ACKNOWLEDGEMENT

The success of this thesis depends on the contributions of many people. In particular, I wish to express gratitude to my advisor, Prof. Pirom Kamol-ratanakul and coadvisor, Assoc. Prof. Somjai Wangsuphachart for their guidances, encouragement and hospitality during the whole training program. Special thanks are also delivered to Asst. Prof. Somrat Lertmaharit for her invaluable comments and suggestions on biostatistics.

I also feel grateful to all professors and instructors of the Clinical Epidemiology / Health Development Program who provide guidance and knowledge that lead to the success of this thesis. Also my appreciation is given to the staffs in Thai CERTC Consortium Office for their constant and generous support through out the program.

I would like to acknowledge the enthusiastic support of the secretarial staff in the Department of Radiology as well as the co-operation by residents in Radiology, Medicine and Surgery Departments, Faculty of Medicine, Chulalongkorn University

Finally I would like to thank Assoc. Prof. Prida Tasanapradit, former Dean of Faculty of Medicine, Chulalongkorn University, Thai CERTC Consortium and particularity thanks for Chulalongkorn University for granting me a scholarship to study in this Clinical Epidemiology / Health Development Program and also Ratchadapiseksompotch Fund which provided me the grant for this thesis.

# สถาบนวทยบรการ จุฬาลงกรณ์มหาวิทยาลัย

# CONTENT

ABSTRACT (THAI)	iv
ABSTRACT (ENGLISH) )	V
ACKNOWLEDGEMENT	vi
LIST OF TABLE	ix
LIST OF FIGURE	X
LIST OF APPENDICES	xi

# CHAPTER

1.	BACK	GROUND AND RATIONALE	1
2.	REVIE	W OF RELATED LITERATURES	3
3.	CONC	EPTUAL FRAMEWORK, RESEARCH	
Q	UESTIO	NS AND RESEARCH OBJECTIVES	7
	3.1	Conceptual Framework	7
	3.2	Research Questions	13
	3.3	Research Objectives	13
4.	RES	EARCH METHODOLOGY	14
	4.1	Research Design	14
	4.2	Population	14

# **CONTENTS** (continued)

		4.2.1 Target Population	14
		4.2.2 Sampled Population	14
		4.2.3 Inclusion Criteria	14
		4.2.4 Exclusion Criteria	14
		4.2.5 Sampling Technique & Sample Size	14
	4.	3 Method	15
	4.	4 Measurement	15
	4.:	5 Data Collection	17
	4.	6 Data Analysis	17
	4.	7 Economic Evaluation	18
	4.	8 Ethical Consideration	19
	4.9	9 Limitation	19
	4.	10 Benefits and Application	19
	4.	11 Obstacles	19
5.	RESUL	TS	20
6.	DISCUS	SSION AND CONCLUSION	50
	6.1 Di	iscussion	51
	6.2 <sup>9</sup> C	onclusion	55
RE	FERENC	CES	57
AP	PENDIC	ES	60
Vľ	ГАЕ	• • • • • • • • • • • • • • • • • • • •	69

## LIST OF TABLES

### Table

page		
5.1	Age distribution of the patient	22
5.2	Characteristic of neurological deficits	22
5.3	Duration of symptom before CT examination	23
5.4	Detail of stroke risks	23
5.5	Preliminary clinical diagnosis	24
5.6	Confidence in diagnosis of clinicians	24
5.7	CT imaging interpretation	25
5.8	Pattern of contrast enhancement in cases with additional	
	CECT were requested	26
5.9	Treatment plan and actual treatment after CT examinati	on
	in NECT group	30
5.10	Treatment plan and actual treatment after CT examinati	on
	in CECT group	31
5.11	Outcome of the patients after treatment	32
5.12	Details of cases that treatment plans were guided by	
	СЕСТ	33

# **LIST OF FIGURES**

# Figure

Page		
3.1	Flow chart diagram of the study	8
5.1-5.6	Patterns of CT findings in group of patients required	
	only NECT	34-39
5.7-5.16	Patterns of CT findings in group of patients that	
	additional CECT were requested	40-49

สถาบันวิทยบริการ จุฬาลงกรณ์มหาวิทยาลัย

### LIST OF APPENDICES

Appendice	S	Page
Ι	CT ordering form for patient presenting with stroke	61
II	CT report form of patients with clinical diagnosis as	
	stroke	63
III	Consent form for CT examination	65
IV	Detail of unit cost of nonenhanced CT (NECT)	66
V	Detail of unit cost of contrast enhanced CT (CECT)	67
VI	Detail of interobserver reliability evaluation for CT	
	interpretation using Kappa Statistics	68

สถาบันวิทยบริการ จุฬาลงกรณ์มหาวิทยาลัย

#### **CHAPTER I**

#### **BACKGROUND AND RATIONALE**

Many of the advances in diagnostic radiology over the past decade have significantly improved the work up of patients undergoing evaluation in emergency departments. Patients with acute traumatic and acute nontraumatic emergencies now benefit from faster and more accurate diagnosis that use newer helical CT, MR imaging and ultrasound protocols as well as advances in image processing, PACS and teleradiology.

At King Chulalongkorn Memorial Hospital, 24-hour CT scanning facilities have been available. A retrospective study of emergency CT scans at this institute in 1988 revealed 665 cases during 6 months. Major indications were stroke (49%) and head injury (19%); positive CT findings were found in 60% of cases.<sup>(1)</sup> During October 1, 1998 to September 30, 1999 emergency CT scans is increased up to 2,821 cases and 2,350 cases (83.3%) are cranial CT scans. A significant number of emergency cranial CT scans were performed both without and with intravenous contrast enhancement (about 55.2 % of cranial CT scan). The purpose of the administration of any contrast material is that of producing density changes within the lesions, thereby facilitating its recognition and separating it from the surrounding normal structures. These studies were requested by the resident or fellow or attending staff from each specialty. These emergency CT scans were preliminary interpreted by radiology residents.

At present, contrast agents used for both CT and MRI of the brain depend on the status of the blood - brain barrier. In the presence of an intact blood - brain barrier, only a few normal structures enhance. The iodinated contrast medium is commonly used in neuroradiologic applications including CT scan. Contrast agents have certain inherent properties. These properties are density, viscosity and osmolality. Inspite of allergic reaction to contrast agent caused by iodine allergy, adverse reactions to contrast media are also initiated by chemotoxic reactions related both to the hyperosmolality of the contrast media and to toxic effects of cation in ionic group. Type of adverse reactions are varies from mild degree to severe reaction. Speculation by several researchers that marked hyperosmolality of contrast media was a major source of adverse reactions led to the development of low osmolar agent.<sup>(2)</sup> However, this new agent is expensive.

Concerning clinical economics, cost identification of contrast enhanced CT is more than nonenhanced CT because process of performing images must be repeated with additional intravenous injection of contrast media and more increase if low osmolar contrast media is used. If adverse reaction to contrast media happens, there will be additional cost for treatment of this reaction. Intangible cost of double radiation exposure is also to be taken into account. Retrospective study by Wood, et al.,<sup>(3)</sup> 1990 concluded that in the acute nontraumatic neurological disorder, if a nonenhanced CT is normal, a contrast study is usually unnecessary. The patients receiving contrast administration after cerebral infarction may have a worse prognosis.<sup>(4)</sup> In economic crisis as this period of time, judgement of using contrast enhanced CT scan in appropriate condition is essential. Use of diagnostic test appears to be of little value in situations in which no change in management result from the use of the test. However, no study concerning clinical economics that reveal cost effectiveness of contrast enhanced CT on the management of the patients with clinical diagnosis of stroke was previously performed. Treatment plan in patient with clinical diagnosis of stroke guided by contrast enhanced CT result will be the primary outcome of this study because stroke is a major indication of nontraumatic emergency cranial CT scan. This outcome will be used for cost effectiveness analysis of contrast enhanced CT (CECT) and nonenhanced CT (NECT).

#### **CHAPTER II**

#### **REVIEW OF RELATED LITERATURES**

Stroke and cerebrovascular accident are terms that relate to a broad category of conditions characterized by the sudden onset of a neurological deficit caused by abnormality of blood supply to central nervous system. Clinical strokes can occur in various settings, including hypertensive hemorrhage and parenchymal hemorrhage from other causes, such as arteriovenous malformation, ruptured amyloid angiopathy, drug abuse and tumors and also subarachnoid hemorrhage due to ruptured aneurysm. However, 80% are caused by infarction, that is, the cessation of blood flow to a specific area for a period of time sufficient to lead to cell death.<sup>(5,6)</sup>

Infarction may be caused by atherosclerotic disease in the vasculature directly supplying the central nervous system (CNS), cardiac emboli or artery to artery emboli within the carotid or vertebral vasculature, lacunar infarction, or other etiologies such as vasculitis and also undetermined etiology.<sup>(5,6)</sup>

In recent years, great strides have been made in understanding the pathophysiological mechanisms of cerebral ischemia and infarction. As more aggressive therapeutic options are explored, including systemic and selective intra-arterial thrombolytic therapies and various brain salvage medications,<sup>(7,8)</sup> early diagnosis undoubtedly will continue to play a critical role. Computed tomography (CT) and magnetic resonance imaging (MRI) can provide significant information to clinicians when such anatomic images are integrated into an understanding of pathophysiology.<sup>(9,10,11,12,13,14)</sup>

Normal mean cerebral blood flow is approximately 50 ml/100 gm. of brain tissue per minute. When cerebral blood flow decreases to below 10 to 15 ml/100 gm./ minute, failure of the oxygen - dependent cellular membrane ion pump occurs, resulting in intracellular accumulation of sodium and potassium. Water then diffuses into cell body

along these new gradients and results in swelling of the cell bodies, cytotoxic edema. Reperfusion, if it occurs within 3 to 6 hours or before perfusion decreases below 10 ml/100 gm./ minute, reverse the changes. This process indicates that reversible ischemia, such as in transient ischemic attacks (TIA), can lead to morphological changes identifiable on imaging studies.<sup>(5,6)</sup>

Approximately 4 to 6 hours after the onset of ischemia, there is break down of the blood - brain barrier (BBB), allowing a marked effux of water and proteins from the intracellular space, vasogenic edema. Vasogenic edema occurs in several pathological process other than ischemia and infarctions such as cerebritis, abscess or tumor. However, in these conditions cytotoxic edema involving the gray matter generally is not observed. It is the combination of cytotoxic and vasogenic edema that gives the typical appearance of the large vessel infarction, that is, parenchymal lucency involving gray and white matter extending to the periphery in a wedge - shaped pattern.

Classically, the diagnosis of stroke has been and remains, primarily a clinical one, ie, the acute onset of a neurological deficit. The role of CT in the hyperacute setting is to rule out mimicking conditions, such as hypertensive hemorrhage and bleeding related to conditions such as amyloid angiopathy, vascular malformation and tumors. Negative CT scan in a patient with an acute neurological deficit is highly suggestive of acute infarction. There are studies showing early CT signs of ischemia, even during the first few hours of ischemic stroke and early CT signs may allow the prediction of further infarct locations and also indicate the degree of severity of ischemia.

Positive findings on initial CT studies are related to gyral changes and those related to the affected vascular itself. As cytotoxic edema develop and the gray matter swells, there is resultant sulcal effacement. The CT attenuation value of the gray matter decreases so the distinction between gray and white matter becomes obscured. Changes involving the affected vasculature relate to slow or absent flow so CT may show hyperdensity from thrombus or embolus in the arteries.<sup>(15,16,17,18)</sup>

In addition to conventional CT imagings, assessment of cerebral perfusion and arterial anatomy in hyperacute stroke with three dimensional functional CT and also CT angiography are new diagnostic procedures that require spiral computed tomography and special software.<sup>(9)</sup> This machine and technique for the study are different from conventional CT scan.

In our current cost - conscious medical economic environment, there is increasing emphasis upon justifying the value of high technology, extensive tests, and procedures. Many studies<sup>(19,20,21)</sup> have evaluated the usefulness of emergency cranial computed tomography (CT) for a variety of clinical problems, including trauma, headaches, ischemia, and seizure. A large proportion of the scans that are obtained to evaluate these problems show no acute abnormality. In many institutions, a significant number of emergency CT scans are performed both without and with contrast administration. Many physicians feel that IV contrast significantly improves the diagnostic yield. The underlying assumption is that nonenhanced CT has a significant false negative rate and that the additional information contributed by contrast administration may alter the patient final status. The exclusion of obstructive hydrocephalus, significant mass effect or intracranial hemorrhage is easily demonstrated by nonenhanced CT, supplying adequate information for immediate patient management. False negative nonenhanced CT studies are well documented in case of meningitis, vasculitis, vascular malformation, acute infarction, subarachnoid hemorrhage, sagittal sinus thrombosis and also metastasis. However, CT studies in acute meningitis and encephalitis, even performed with contrast, may well be unremarkable and lumbar puncture is needed for definitive diagnosis as well as condition of subarachnoid hemorrhage. When subarachnoid hemorrhage is evident, further angiography is needed. Magnetic resonance imaging (MRI) is now the test of choice in diagnosis of metastasis and superior sagittal sinus thrombosis. However if MRI is not available, contrast enhanced CT scan may demonstrate evidence of thrombosis. Normal CT findings are common in case of acute infarction. The use of CT in this setting is primarily to exclude hemorrhage if anticoagulation or intravascular thrombolytic therapy is being considered or to exclude a mass which may simulate an infarct.

Retrospective study by Wood, et al., 1990<sup>(3)</sup> concluded that in the acute nontraumatic neurological disorder, if a nonenhanced CT is normal, a contrast study is usually unnecessary. A retrospective study suggested that patients receiving contrast administration after cerebral infarction may have a worse prognosis.<sup>(4)</sup> However, in real practice, contrast administration either from clinician or radiologist is mostly requested to avoid false negative including stroke condition.

This study partly aims to confirm Wood's conclusion about 10 years ago in the subgroup of clinically stroke criteria using more promissible prospective methodology including clinical economic evaluation that no study is now available about topic of clinical economics.

สถาบันวิทยบริการ จุฬาลงกรณ์มหาวิทยาลัย

#### **CHAPTER III**

# CONCEPTUAL FRAMEWORK, RESEARCH QUESTION AND RESEARCH OBJECTIVES

#### 3.1 Conceptual Framework

A framework for clinical evaluation of CECT as a diagnostic test for patient with clinical diagnosis of stroke includes the following steps.

1. Computed tomography (CT) of the brain is generally accepted to be a diagnostic test to detect abnormality in this group of patients.

2. Nonenhanced computed tomography (NECT) can demonstrate abnormality that is necessary for therapeutic decision by abnormal density, location of the lesion and mass effect specific for ischemic stroke and also hemorrhagic stroke in specific location for specific disease such as hypertensive bleeding.

3. Contrast enhanced computed tomography (CECT) can demonstrate abnormality other than ischemia or hemorrhage in group of patients with clinical presentation same as infarction such as tumor, infection and subdural hematoma due to pattern of abnormal enhancement and abnormal vessels that can be demonstrated in case of vascular malformation or aneurysm.

4. Confidences of diagnosis and treatment plan made by clinicians depend on history taking, physical and neurological examination, diagnostic test and also experience of clinicians.

5. The change in management from the result of CT scan is expected to improve the ultimate outcome which is decreased mortality or morbidity or improved the quality of life.

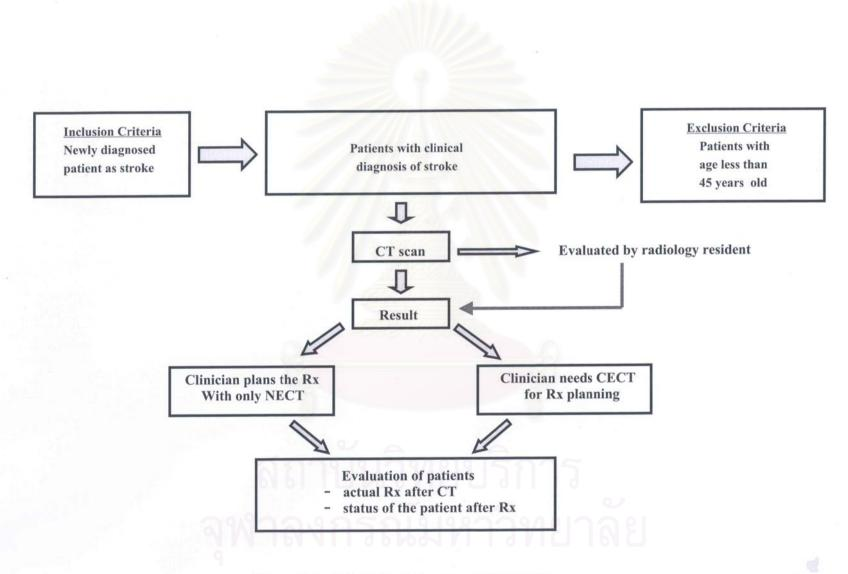

Figure 3.1 : Flow chart diagram of the study

The proportion of cases which required CECT that change treatment plan from stroke to others will be the outcome of this study and it will be used to identify cost effectiveness of CECT.

#### 3.1.1 Operational Definition

1. Stroke - Any sudden or acute neurological deficit due to damage to the brain or central nervous system caused by abnormality of blood supply. Clinical diagnoses are seldom absolute certainties. Although focal neurological deficits may be most evident, some important symptoms such as severe headache, nausea, vomiting and alteration of consciousness are associated ancillary symptoms. These symptoms also weight the probabilities of different stroke mechanism.

There are two major categories of brain damage in stroke patients :

1. <u>Ischemic stroke</u> - a lack of blood flow, can be further subdivided into three different mechanism : thrombosis, embolism and decreased systemic perfusion.

2. <u>Hemorrhagic stroke</u> - the release of blood into the extra vascular space within the cranium, can be furthered subdivided into two subtypes : subarachnoid and intracerebral hemorrhage. (with and without intraventricular hemorrhage)

2. Computed Tomography - X-ray computed tomography that can demonstrate cross-sectional image of the organ.

<u>Nonenhanced CT (NECT)</u> - A diagnostic imaging using computed tomography without intravenous injection of contrast media during examination.

<u>Contrast enhanced CT (CECT)</u> - A diagnostic imaging using computed tomography with intravenous injection of contrast media during examination.

Normal findings of nonenhanced and contrast enhanced CT scan of the brain

- Normal density of gray matter and white matter of brain parencyma.
- Normal physiologic calcification in specific anatomical location related to patient age.

- Normal size of the ventricular system and subarachnoid space related to patient age.
- No evidence of displacement of midline structures.
- Normal enhancement of specific areas of the brain. (enhanced CT) Abnormal findings demonstrated by nonenhanced CT scan.
- Hydrocephalus and level of obstruction.
- Diffuse or focal brain edema.
- Intraparenchymal and extraparenchymal mass lesions (solid or cystic).
- Abnormal calcification.
- Hemorrhage (intraparenchyma, intraventricular, subarachnoid, sudural or epidural areas).
- Mass effect (effaced sulci, compressed ventricle, displacement of midline structure, herniation).
- Brain atrophy (diffuse or focal)

Additional abnormal findings demonstrated by contrast enhanced CT :

(areas of impaired blood - brain barrier, vascular structure).

- parenchymal enhancement.
- ependymal enhancement.
- leptomeningeal enhancement.
- abnormal thick dural enhancement.
- abnormal vessels.

The abnormal CT findings in ischemic stroke <sup>(22, 23)</sup> will be described in terms of abnormal density of brain parenchyma, brain swelling, location and size of the lesion related to vascular anatomy and abnormality of the vessel, itself.

• Pattern of abnormal CT findings will be categorized into acute brain infarction, subacute brain infarction, chronic infarction and specific ischemic pattern using the following criterias :

Acute infarction - normal finding.

- blurring of the clarity of the internal capsule.
- loss of distinction between the insular ribbon cortex and the adjacent white matter.
- swelling of cortical gray matter resulting in mild effacement of interposed sulci.
- "dense MCA sign "secondary to lodged embolus or thrombus in the middle cerebral artery.
- "hemorrhagic infarct " due to hemorrhage into an infarct presented as small hyperdense bands within the confines of a hypodense infarct, found most often in the brain cortex and at the infarcted margins.
- Subacute infarct increasingly prominent subtle CT change that characterize acute period and correspond to a known vascular distribution.
  - increased mass effect.
  - evidence of abnormal contrast enhancement, usually peripheral and ring like or gyriform pattern.
- Chronic infarct resolved brain edema.
  - 551191987779/
    - encephalomalacia.
    - shrunken gyri, enlarged sulci and adjacent ventricular dilatation.

Specific ischemic pattern

- Watershed infarction.
- Lacunar infarction.
- Venous infarction.

3. Contrast media (CM) (water soluble iodinated contrast media)Iodinated contrast media is directly imaged by its attenuation of an x-ray beam.High osmolar CM is ionic compound with osmolality about 5 times of the

Low osmolar CM is ionic or nonionic compound with osmolality about 2 times more than or equal to blood.

blood.

Side effects that may happen when intravenous contrast media is used; classify into

- 1. Mild reaction side effects considered physiologic, no treatment.
- 2. Moderate reaction transient, non -life threatening, occasionally treated.
- 3. Severe reaction life threatening, treatment and hospitalization required.

Incidence of adverse reaction caused by low osmolar CM is less than high osmolar CM about 4 times.<sup>(24)</sup>

4. Treatment Planning - Treatment planning for acute stroke syndrome in King Chulalongkorn Memorial Hospital will depend on findings demonstrated by emergency CT scan.

- 4.1 Hyperdensity (hemorrhage) with mass effect consult neurosurgery.
- 4.2 Nonstroke appropriate consultation and treatment.
- 4.3 Normal or hypodensity (ischemic stroke) will be divided into 5 subgroups.

- Definite time of onset less than 3 hours with normal CT scan - consider thrombolytics.

- Large infarct with midline shift or herniation - consider surgical decompression.

- Large infarct without midline shift or herniation - close observation for brain edema, hemorrhagic transformation, brain herniation and avoid anticoagulant in the first 4 days.

- Medium sized infarct consider anticoagulant.
- Lacunar infarct consider antiplatelet.

5. Cost effectiveness of CECT : Cost of the test per case which treatment plan is guided by the result of CECT.

#### 3.2 <u>Research Questions</u>

Primary : Considering all cranial computed tomography required for patients with clinical diagnosis of stroke, what is the proportion that contrast enhanced computed tomography (CECT) is essential for treatment planning ?

Secondary : 1. What is the reason that CECT is requested by clinicians?

2. How much does it cost per treatment plan that change from stroke to the other for patients with clinical diagnosis of stroke guided by CECT (cost effectiveness of CECT) ?

#### 3.3 <u>Research Objectives</u>

1. To identify the therapeutic impact of CECT that the treatment plan made by clinicians are altered as a result of application of CECT in patient with clinical diagnosis of stroke.

2. To identify the reasons why CECT allows clinicians to be more confident of their treatment plan in patient with clinical diagnosis of stroke.

3. To determine the cost effectiveness of CECT as a diagnostic test for treatment plan with good outcome in patient with clinical diagnosis of stroke.

#### **CHAPTER IV**

#### **RESEARCH METHODOLOGY**

The design of the study will be "observational prospective descriptive study" to identify the proportion of the adult patients with clinical diagnosis of stroke who require CECT that change treatment plan from stroke to others. The reason that CECT is requested by clinicians and also cost effectiveness of CECT will be evaluated.

#### 4.1 <u>Research Design</u>

Obserbvational prospective descriptive study

#### 4.2 **Population**

#### 4.2.1 Target population

Adult patients with clinical diagnosis of stroke.

#### 4.2.2 Sampled population

Patients with clinical diagnosis of stroke who meet the following eligible criteria.

#### 4.2.3 Inclusion criteria

Newly diagnosed patients with clinical diagnosis of stroke evaluated by computed tomography at Department of Radiology, King Chulalongkorn Memorial Hospital., (less than two week)

#### 4.2.4 Exclusion criteria

The patients with age less than 45 years old because the relative incidence of the various causes of stroke is different from the older and different treatments are needed in young adult.

#### 4.2.5 Sampling Technique : Data from every case will be collected

<u>Sample size:</u> Because objective of this study is to estimate the proportion of necessary CECT as the diagnostic test for treatment plan in patient with

clinical diagnosis of stroke so formula for estimated proportion is used as follows (with 95% confidence interval)

 $Z^{2}\Omega p (1-p)/d^{2}$ n proportion of treatment plan guided by CECT =  $0.2^{(3,4)}$ p 1 - 0.2 = 0.81 - p = acceptable error = 0.05d = (two tails) Z<sub>0.05</sub> 1.96 =  $1.96^2 (0.2) (0.8) / (0.05)^2 = 246$  cases n =

For incomplete questionnaire dropouts, we should add 10 percent of sample size. There for total of 271 patients are required.

#### 4.3 <u>Method</u>

- Prospective study of CT examination of the brain in patient presenting with clinical diagnosis of stroke from April 1, 2000 to November 30, 2000.

- CT scan of the brain was performed with informed consent.

- CT result was evaluated and reported by radiology resident in charge.
- Clinicians planned the treatment after CT result.

- Patient's condition was evaluated 2 weeks after CT examination to evaluate the validity of the treatment plan and before the patient is discharged from the hospital to evaluate patient outcome.

- Interobserver reliability of CT interpretation between radiology resident and neuroradiologist was randomly performed to assess the resident's capacity (every 5 cases).

#### 4.4 **Observation and Measurement**

#### 1. Independent variables

1.1 Patient

1.1.1 <u>Clinical evaluation</u> - patients with acute nontraumatic neurological deficit were clinically diagnosed as stroke by history taking, physical and neurological examination and also necessary laboratory tests.

- 1.1.2 <u>Recording chart</u> the following informations were collected.
  - Age, sex, hospital number, chief complaint, underlying disease, time from onset of symptom to CT examination, vital sign, neurological sign
  - Preliminary diagnosis by clinician
  - Reason that additional CECT was required for CT examination
- 1.2 CT machine and process of performing the images :

To make this step valid and reliable, we listed the step and procedure for performing CT scan as the followings

- We used new model 4<sup>th</sup> generation CT machine (General Electric Sytec 4000).
- The CT machine was calibrated every month.
- The images were performed using standard protocol for brain imaging as the followings.
  - axial plane parallel to an orbitomeatal line
  - 5 mm. interval through the posterior cranial fossa and 10 mm. interval through supratentorial compartment.
  - repeated study after intravenous injection of contrast media (300 mg. Iodine/ml) 50 ml., about 1 ml/kg body weight in case that CECT was requested.
  - CECT was not performed in case of impaired renal function and case of high risk to develop adverse reaction to contrast media.
    - for the CECT cases, gray scale quality of image was controlled by the same window and level.
- 1.3 Image interpretation

CT findings were evaluated by radiology resident. For criterion validity, we used standard criteria for diagnosis abnormality proved by many experts.<sup>(4,9,22,23)</sup>

For reliability of image interpretation between radiology resident and neuroradiologist, Kappa - statistics was used to test inter - observer reliability (one every 5 cases) because the study will be preliminary interpreted by radiology residents.

#### 2. Dependent variables

- 2.1 CT findings
- 2.2 Treatment plan of each individual guided by information from CT.
- 2.3 Patient outcome

#### 4.5 Data Collection

All the results were recorded in the questionnaire (appendix I and II)

- 1. Administrative data name, hospital number
- 2. Zero state variables age, sex, time from the onset of symptom to CT examination
- 3. Outcome variables
  - Numbers of cases which CECT were requested and reasons that clinicians require CECT.
  - Patterns of CT findings in cases which CECT were requested.
  - Patterns of CT findings in cases which CECT were not requested.
  - Number of cases which treatment plan were guided by the result of CECT.
  - The patient's condition 2 weeks after CT examination.
  - The treatment plan after CT examination versus the actual treatment as validity check.
  - Status of the patients when the patient was discharged from the hospital, checking for outcome inprovement due to the treatment guided by the CT

result.

#### 4.6 Data Analysis

1. Zero state variables were analyzed by descriptive statistics

age	-	mean and range
sex	-	proportion
time	-	mean and range

2. Outcome variables were analyzed by descriptive statistics as proportion of cases with treatment plan guided by result of CECT to total cases that CECT were requested by clinician in patient with clinical diagnosis of stroke.

#### 4.7 **Economic Evaluation**

#### Cost identification:

Calculation of cost involved in the disease or medical care service including the followings:

- direct medical cost 1. Direct cost
  - direct nonmedical cost
- 2. Indirect cost
- 3. Intangible cost

Only direct medical cost (cost of NECT and CECT) was analyzed for cost identification of these diagnostic tests. However, there were also intangible cost in this study that could not be analyzed. These were anxiety for risk of developing adverse reaction caused by contrast media and also uncomfortable feeling of the patient when adverse reaction happened.

The direct cost included labor cost, material cost, capital depreciation cost of CT study as the followings :

Labor cost -	•	radiologist, technician, clerk, worker
Material cost -		film & development solution (developer and
		fixer) envelope, contrast media, syringe &
		needles.
0		

Capital depreciation cost - CT machine, film processing machine, x-ray tube

However, if adverse reaction to contrast media happened, cost of adverse reaction treatment was also included.

#### **Cost effectiveness of CECT :**

Cost effectiveness of CECT was calculated from cost effectiveness ratio as the following :

Total cost of CECT samples in this study divided by proportion of cases with treatment plan guided by result of CECT.

#### 4.8 **Ethical Consideration**

Although this was an observational, descriptive study, the CT scans were performed with informed consent.

#### 4.9 Limitation

No definite gold standard in diagnosis of the CT findings, only criterion validity and clinical course of the patient as well as follow – up outcome were used in this study.

Contrast enhanced CT scan was not performed in case of impaired renal function and in case of high risk for adverse reaction development.

#### 4.10 Expected Benefit & Application

Decreased number of contrast enhanced CT scan as investigation for patient with clinical diagnosis of stroke will decrease the expenditure and also decrease risk of adverse reaction to contrast media.

# จุฬาลงกรณมหาวทยาลย

#### 4.11 Obstacles

Optimum time to evaluate patient outcome should be 3 months after treatment. However, evidence from previous stroke records showed that only a few cases can be followed up 3 months after treatment. To solve this problem, the patient outcome was evaluated by status of the patients when they were discharged from the hospital.

#### **CHAPTER V**

#### RESULTS

#### 5.1 Characteristics of Patients

A total of 257 patients with clinical diagnosis of stroke that CT scans were requested for treatment plan in King Chulalongkorn Memorial Hospital during June 2000 to September 2001 were included in this study. Of these 257 patients, 132 were male and 125 were female with mean age about 64 years old (range from 46 to 91 year old) as shown on *Table 5.1* 

The patients presented with acute neurological deficits with various symptom and sign as demonstrated on *Table 5.2* and duration of symptom before CT examination as demonstrated on *Table 5.3* 

Stroke risks including diabetes mellitus, hypertension, cardiovascular disease, smoking, hyperlipidemia and previous CVA were detected in 239 cases (93%) as demonstrated on *Table 5.4* 

#### 5.2 Primary Outcome Analysis

Considering all cranial computed tomography required for patients with clinical diagnosis of stroke, what is the proportion that contrast enhanced computed tomography (CECT) essential for treatment planning ?

#### 5.2.1 The preliminary clinical diagnosis.

All CT examinations were requested in emergency time by neurology resident in 164 cases (63.8 %), internal medicine resident who rotating to neurology in 89 cases (34.6 %) and neurosurgery resident in 4 cases (1.6 %)

The preliminary clinical diagnosis are demonstrated on *Table 5.5* 

The confidence in clinical diagnosis were also evaluated in 243 cases as demonstrated on *Table 5.6* with mean about 87.5% (range from 20% to 100%).

#### 5.2.2 Number of cases with CECT are requested.

The clinicians required only NECT scan for treatment in 79.8% of the cases (205/257). Only 52 cases (20.2%) that CECT were requested and in only 5 cases (9.6%) that treatment plan was changed. The 95% confident that CECT will be requested for patient with clinical diagnosis of stroke in this study falls between 15.2% and 24.9% (80% of stroke caused by infarction)<sup>(5,6)</sup>

#### 5.2.3 Patterns of CT findings

The results of CT scans were evaluated by radiology resident including 230 cases (89.5 %) by the first year residents, 24 cases (9.3 %) by the second year residents and 3 cases (1.2%) by the third year resident. The scans were reviewed by neuroradiologist in one every 5 cases. The interobserver reliability is about 0.89 using Kappa statistics.

The CT interpretations are demonstrated on *Table 5.7*. Pattern of contrast enhancement in cases with additional CECT were requested are demonstrated on *Table 5.8* 

Samples of CT findings in group that only NECT were requested are demonstrated on *Figure 5.1- 5.6* and in group with additional CECT are demonstrated on *Figure 5.7-5.16* 

#### 5.2.4 Treatment planning and outcome of the patients.

The treatment planning and the actual treatment of two groups of these patients are demonstrated with the patient's condition at least 2 weeks after treatment on *Table 5.9*, *5.10 and 5.11*.

In conclusion only 5 cases in 52 cases that CECT is essential for treatment planning. Details of these cases are demonstrated on *Table 5.12*.

Age rang (years)	NO. of patients (%)
> 45 - 50	33 (12.8%)
51 - 60	72 (28%)
61 - 70	81 (31.5%)
71 - 80	48 (18.7%)
81 - 90	20 (7.8%)
> 90	3 (1.2%)
Total	257 (100%)

## Table 5.1Age distribution of the patients

(mean 64 years old, SD 11.04 minimum 46 years old, maximum 91 years old)

<u>Table 5.2</u>	Characteristic	of neuro	logical	deficits
------------------	----------------	----------	---------	----------

Symptom & Sign	NO. of patients (%)			
	NECT		СЕСТ	
Focal neurological deficit	159	(77.6%)	39	(75%)
Severe headache	6	(2.9%)	2	(4%)
Nausea, vomiting	2	(1%)	2 1	(2%)
Alteration of conscious	30	(14.6%)	5	(9.5%)
Others (seizure, dysarthria, aphasia,	8	(3.9%)	5	(9.5%)
vertigo, visual hallucination, stiffneck)				
Total	205	(100%)	52	(100%)

Duration of symtom	NO. of pa	NO. of patients (%)		
	NECT	СЕСТ		
Less than 1 day	137 (66.8%)	<b>26</b> (50%)		
Between 1 day – 3 days	44 (21.4%)	13 (25%)		
Between 3 days – 7 days	18 (8.9%)	11 (21%)		
Between 1 – 2 weeks	6 (2.9%)	2 (4%)		
Total	205 (100%)	52 (100%)		

# Table 5.3Duration of symptom before CT examination

Table 5.4 Detail of stroke risks

Risks	NO. of patients (%) *		
Diabetes mellitus	66 (25.7%)		
Hypertension	144 (56%)		
Cardiovascular disease	28 (10.9%)		
Smoking	17 (6.6%)		
Hyperlipidemia	15 (5.8%)		
Previous CVA	15 (5.8%)		

\* more than one risk are detected in some patients

Diagnosis	NO. of patients (%)		
	NECT	СЕСТ	
Ischemic stroke	<b>165</b> (80.5%)	<b>37</b> (71%)	
Hemorrhagic stroke	34 (16.6%)	<b>9</b> (17%)	
Indetermine	6 (2.9%)	<b>6</b> (12%)	
Total	205 (100%)	52 (100%)	

# Table 5.5Preliminary clinical diagnosis

# Table 5.6Confidence in diagnosis of clinicians

### (no answer in 14 cases)

Percent of confidence in diagnosis	NO. of patients (%)		
< 30	3 (1.2%)		
31 - 40	0 (0%)		
41 – 50	15 (6.2%)		
51 - 60	7 (2.9%)		
61 – 70	22 (9.1%)		
71 - 80	<b>42</b> (17.3%)		
81 – 90	25 (10.3%)		
91 – 100	<b>129</b> (53%)		
Total	243 (100%)		

CT Diagnosis	NO. of patients (%)		
	NECT	СЕСТ	
Normal	<b>33</b> (16.1%)	<b>9</b> (17.3%)	
Ischemic infarct	<b>129</b> (62.9%)	<b>29</b> (55.8%)	
Intracerebral hemorrhage	37 (18%)	<b>10</b> (19.2%)	
Intraventricular hemorrhage	*8	**3	
Extracerebral hemorrhage	4 (2%)	2 (3.8%)	
Others (NECT – post op. Rt. frontal lobe	1 (0.5%)	2 (3.8%)	
hematoma, CECT – AVM, mass)			
Total	205 (100%)	52 (100%)	

# **<u>Table 5.7</u>** CT imaging interpretation

\* Associate with intracerebral hemorrhage in 7 cases

**\*\*** Associate with intracerebral hemorrhage in 3 cases

# สถาบันวิทยบริการ จุฬาลงกรณ์มหาวิทยาลัย

# Table 5.8Pattern of contrast enhancement in cases with<br/>additional CECT were requested

Ring or nodular enhancement Gyral enhancement Abnormal enhanced vessel	NO. of patients (%)				
No enhancement	45	(86.7%)			
Ring or nodular enhancement	2	(3.8%)			
Gyral enhancement	2	(3.8%)			
Abnormal enhanced vessel	1	(1.9%)			
Others (enhanced membrane)	2	(3.8%)			
Total	52	(100%)			



## 5.3 Secondary Outcome Analysis

Reason that CECT is requested by clinicians?

A total of 52 cases in 257 cases that additional CECT were requested due to the following reasons

-	confirmed diagnosis of stroke	9	cases	(17.3%)
-	to assess size, location and abnormal vessel	5	cases	(9.6%)
-	to reassure patient or family	-	cases	
-	to exclude other disease	16	cases	(30.8%)
-	to satisfy myself for legal purpose	-	cases	

No answer for reason of the request in 22 cases (42.3%) including 16 cases of ischemic infarcts, 2 cases of intraparenchymal hemorrhage and normal CT in 4 cases.

## 5.4 <u>Cost – effectiveness Analysis</u>

Only direct cost of imaging procedure and effectiveness of the investigation were analyzed. The main outcome measurement in this analysis was cost per treatment plan that change from stroke to the other for patients with clinical diagnosis of stroke guided by CECT.

**5.4.1** *Cost – effectiveness ratio* (Baht/one patient that treatment plan was changed by CECT) was analyzed by using.

Cost – effectiveness ratio	=	cost of CE	ECT	_
		Effectiveness	of CEC	Т
Cost of CT scan				
• Nonenhar	nced CT s	scan including		
Capital co	ost	=	1,656	Baht
(CT mach	nine, Auto	omatic Film Pro	ocessor	, x-ray tube / case)
Labor cos	st	=	408	Baht
(radiologi	ist, techni	cian, clerk, wo	orker /ca	ase)
Material of	cost	=	38	Baht
(film, dev	veloper, e	nvelope/case)		

total cos	<i>t</i> =	1,656 + 408 + 38
	=	2,102 Baht
• Contrast enh	anced CT scan incl	luding
Capital cost	=	2,106 Baht
(CT machine	e, Automatic Film I	Processor, x-ray tube / case)
Labor cost	=	408 Baht
(radiologist,	technician, clerk, v	worker /case)
Material cos	t =	270 Baht
(film, devel	oper, contrast med	dia, syringe and needle, envelope
case)		
Total co.	st =	2,106 + 408 + 270
	=	2,784 Baht / case

#### Effectiveness

Stroke patients who need CECT for treatment plan = 5 cases from 52 cases

 $\frac{\text{CEA of enhanced CT}}{5} = \frac{2,784 \times 52}{5} = 29,000 \text{ Baht}$ 

#### 5.4.2 Sensitivity analysis (varying the cost of contrast media)

In this study, there is moderate adverse reaction to contrast media happened in one case (angioedema with urticaria)

Adverse reaction to contrast media will be decreased if nonionic contrast media (low osmolarity contrast media) is used instead of ionic contrast media (high osmolarity contrast media). However the price of contrast media will increase up to 417 Baht/case. If the nonionic contrast media is used, cost /case will be 3,024 Baht

$$CE \text{ of } CECT = 3,024 \times 52$$
$$= 31,500 \text{ Baht}$$

/

## 5.4.3 Opportunity Cost

If CECT is requested, more time will be need for the examination and other acutely illed patients that also need CT scan will loss opportunity for rapid life saving management. For example, time for CT brain in case of head injury.



# สถาบันวิทยบริการ จุฬาลงกรณ์มหาวิทยาลัย

# Table 5.9 Treatment plan and actual treatment after

# CT examination in group of NECT

Actal treatment	Surgery because of	Treatment as	Treatment as ischemic stroke								
Treatment plan	hemorrhage	non-stroke	Thrombolysis	Surgical decompression	Close observation	Anticoagulant or antiplatelet	No information				
Surgery because of	<u>(</u>		10	Marala I.							
hemorrhage	9	-			15	-	6	30			
Treatment as non-stroke	-	2		-	2	4	1	9			
Treatment as ischemic stroke			12513	10 VISIANA							
Thrombolysis	-	2	~	-		2	-	-			
Surgical decompression		-	-			-					
Close observation		2	-		18	11	1	32			
Anticoagulant or antiplatelet	-	3	-	-	18	92	8	121			
No information	1	1	ie !		4	2	5	13			
Total	10	8	0.10.12	00001014	57	109	21	205			

กลงกรณ์มหาวิทยาลัย

# Table 5.10 Treatment plan and actual treatment after

Actal treatment	Surgery because of Treatment as Treatment as ischemic stroke						. N. 45	Total
Treatment plan	hemorrhage	non-stroke	Thrombolysis	Surgical decompression	Close observation	Anticoagulant or antiplatelet	No information	
Surgery because of				Michael I.				
hemorrhage	4	1.14	1.4	a.a.a.	3		3	10
Treatment as non-stroke		5		Standard - Colored	-	-		5
Freatment as ischemic stroke		22 전 4	BIG) N	11. 11. 11. 200				
Thrombolysis						- ,	-	-
Surgical decompression		70 - A	-					1.5
Close observation		1		1	1	3	S	6
Anticoagulant or antiplatelet		Sec	10.00	-	2	17	1	20
No information	-	1			-	6	4	11
Total	4	7		1	6	26	8	52

# CT examination in group of CECT

Status of the patients after treatment	NO. of patients (%)				
	NECT	CECT			
Improvement	114 (55.6%)	<b>27</b> (51.9%)			
Stable	25 (12.2%)	7 (13.5%)			
Death	22 (10.7%)	7 (13.5%)			
Refer to other hospital	11 (5.4%)	<b>3</b> (5.7%)			
Loss follow up	33 (16%)	<b>8</b> (15.4%)			
Total	205 (100%)	52 (100%)			

# Table 5.11Outcome of the patients after treatment



No.	Sex	Age (year)	Symptom	NECT findings	CECT findings	Treatment	Outcome
1	male	63	Visual hallucination for 5 days	Abnormal mixed low and high density at left occipitoparietal lobe	Serpiginous enhancement of abnormal vessels with dilated left posterior cerebral artery	Surgery	Improve
2	female	48	Headache with focal neurological deficit for 1 week	Low density areas in left frontal lobe and pons with obstructive hydrocephalus	Ring enhancement around the lesions (about 2 cm in diameter) with surrounding brain edema	Surgery (Pathology – Squmous cell CA)	Refer
3	female	74	Underlying CA colon with focal neurological deficit and alteration of conscious for 4 day	Bilateral crescent shaped subdural collection at frontoparietal areas	No enhancement	Medical treatment for hepatic encepalopathy	Improve
4	female	72	Alteration of conscious with focal neurological deficit for 1 day (underlying CA lung)	Diffuse low density area at region of pons	No enhancement	Conservative treatment	Death
5	female	53	Severe headache, nausea vomiting and alteration of consciousness for 1 day (underlying mitral stenosion on coumadin)	Mixed iso and hyperdensity cresent shaped lesion at peripheral aspect of left frontotemporal area	Thin enhanced membrane of subdural collection	Surgery (burr hole) - remove subdural hematoma	Improve

# Table 5.12 Details of cases that treatment plans were guided by CECT

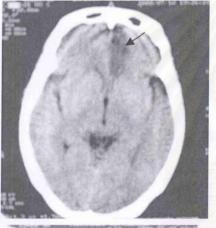

A

С

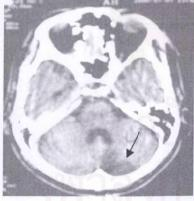

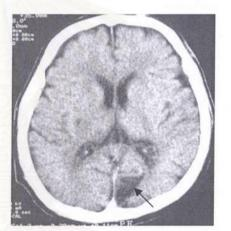

Figure 5.1 : Three cases of NECT show pattern of abnormal low density involving both gray and adjacent white matters of ischemic infarcts ( arrow ) at region of left frontal lobe ( A ), left occipital lobe ( B) and left cerebellar hemisphere ( C ).

В

•

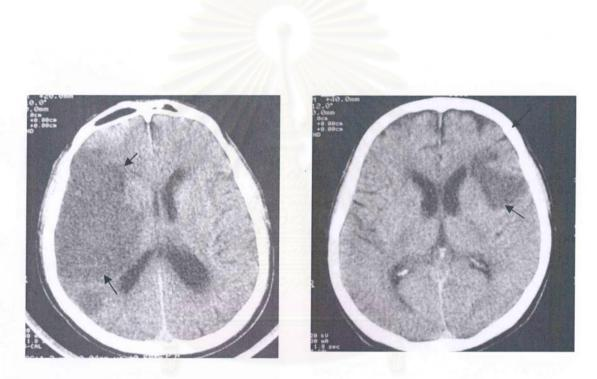

Figure 5.2 : NECT scans in two cases reveal large areas of low density involving gray and white matters of right frontotemporal lobes, right insular lobe and also right basal ganglia with effacement of adjacent sulci and right sylvian fissure (A) and lesion involving left frontal lobe and left insular lobe (B) representing areas of ischemic infarcts caused by deminished blood flow in middle cerebral artery.

A

4

В

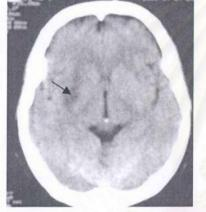

A

В

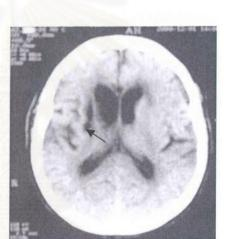

С

Figure 5.3 : Small areas of low density ( arrow ) of acute infarction in right external capsule and putamen ( A ), genu of left internal capsule ( B ), low density of chronic infarct or old hematoma in right basal ganglia with focal dilated adjacent right lateral ventricle ( C ) demonstrated by NECT scans in three cases.

s.

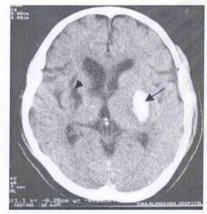

A

С

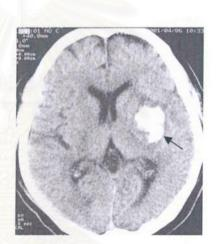

В

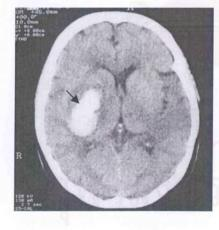

Figure 5.4 : NECT scans in three cases show pattern of hyperdensity of hypertensive bleeding (arrow) in left basal ganglia with mass effect (A& B), in right basal ganglia with mass effect (C) and low density of old hemorrhage (arrow head) in right basal ganglia (A).

5

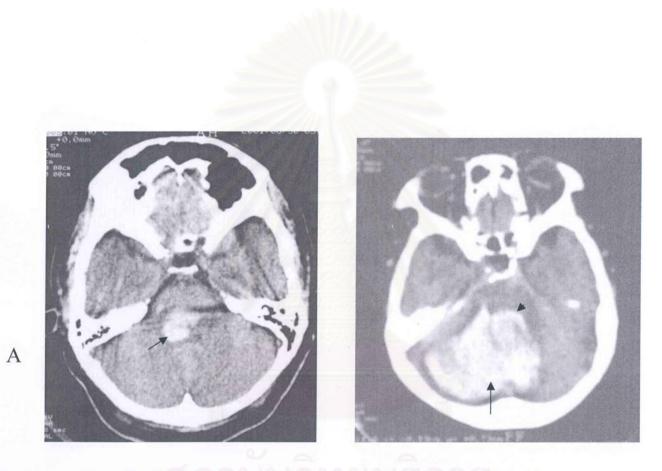

Figure 5.5 : NECT scans show small high density area of acute hemorrhage ( arrow ) in posterior aspect of pons on the right side ( A ) and massive bleeding in right cerebellar hemisphere with extension of bleeding ( arrow head ) into fourth ventricle ( B ) in cases of hypertensive bleeding.

В

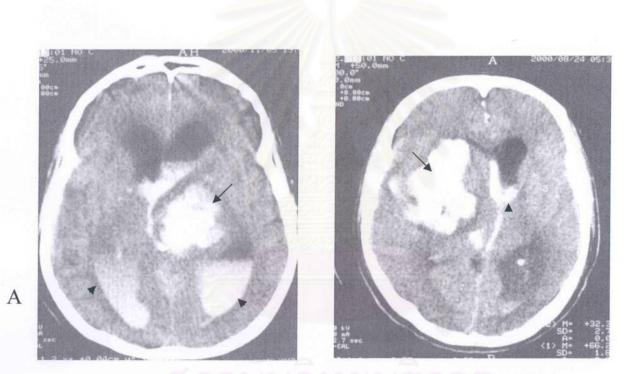

Figure 5.6: NECT scans in two cases reveal large areas of acute hemorrhage (arrow) in left thalamus (A) and right basal ganglia (B) with extension of bleeding into dilated ventricular system (arrow head).

В

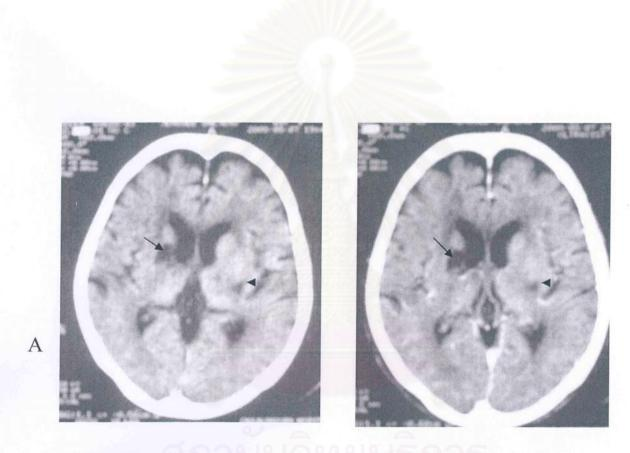

Figure 5.7 : NECT scan (A) shows low density areas of lacunar infarcts in anterior limb of right internal capsule (arrow) and posterior aspect of left external capsule (arrow head) without evidence of enhancement on CECT (B).

B

..

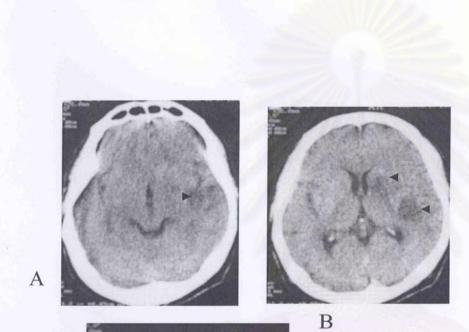

D

С

Figure 5.8 : A case of acute infarcts with low density areas (arrow head) involving part of left basal ganglia, left insular lobe and left temporal lobe seen on NECT (A & B) with only minimal nodular enhancement at region of left insular lobe seen on CECT (C & D).

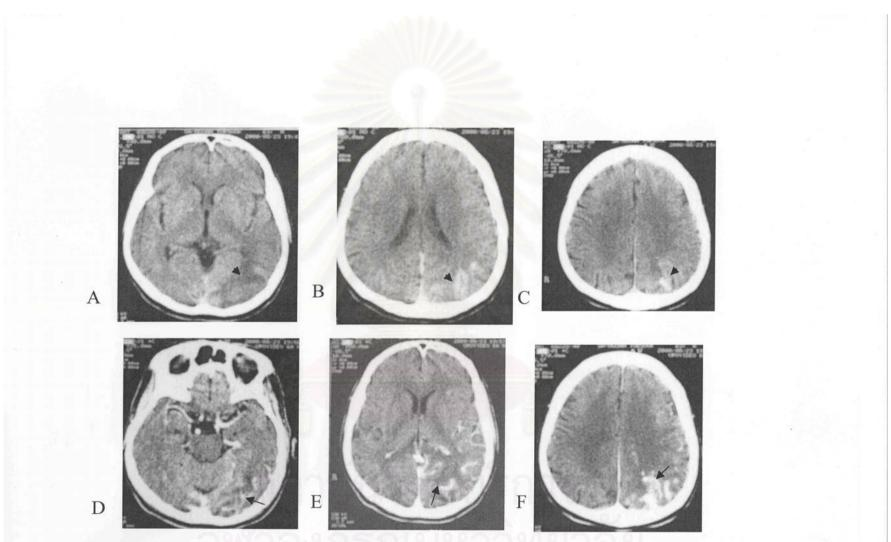

Figure 5.9: A case of left occipital lobe arteriovenous malformation (AVM) with inhomogeneous low density in left occipital lobe and tubular area of high density in adjacent left parietal lobe (arrow head) seen on NECT (A,B,C). Serpiginous enhancement of abnormal vessels with dilated left posterior cerebral artery are demonstrated (arrow) on CECT (D, E, F).

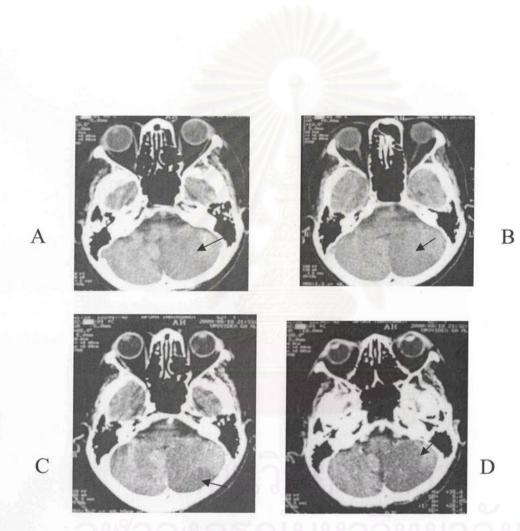

Figure 5.10: Low density area of acute infarct ( arrow ) in posteromedial aspect of left cerebellar hemisphere is demonstrated on NECT ( A & B ) without abnormal enhancement of this lesion on CECT ( C & D ).

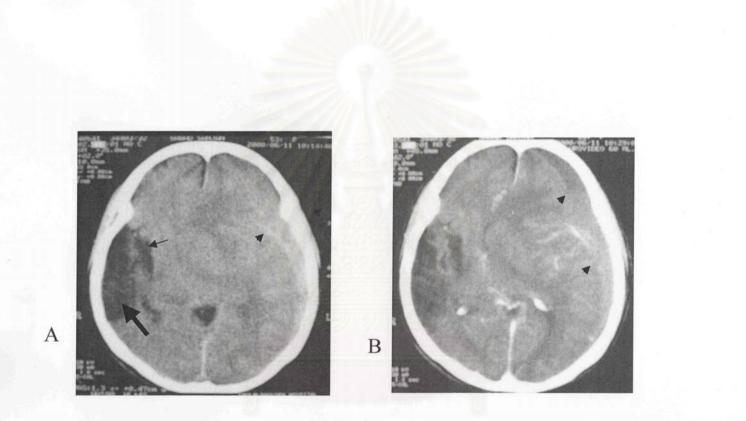

Figure 5.11: NECT shows subdural hematoma over left frontotemporal area (arrow head) causing marked displacement of midline structures to the right (A). The hematoma is well seperated from adjacent brain by thin enhanced membrane (arrow head) on CECT (B). Low density area of old infarct is also noted in right temporal lobe (large arrrow) and also possibly low density area of old hemorrhage (small arrow) in right external capsule.

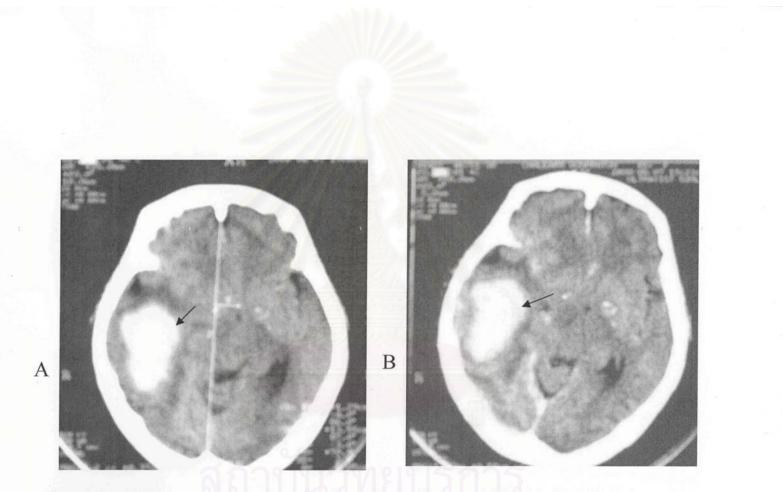

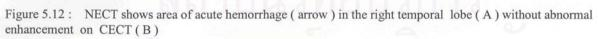

Ο.

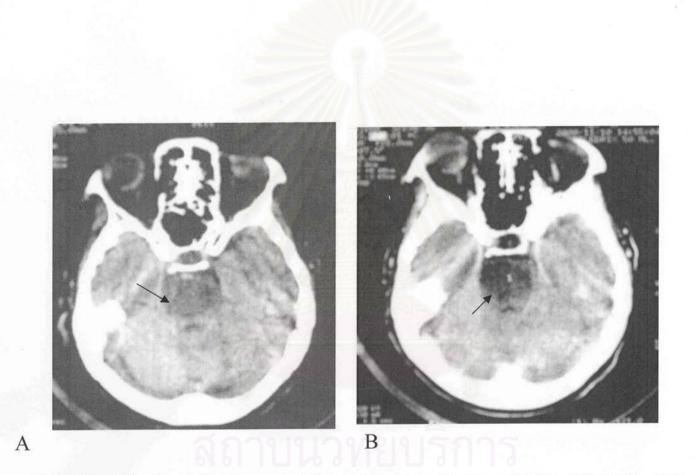

Figure 5.13 : Diffuse low density in the pons due to ischemic infarct ( arrow ) is seen on NECT ( A ) without enhancement of this lesion on CECT ( B ).

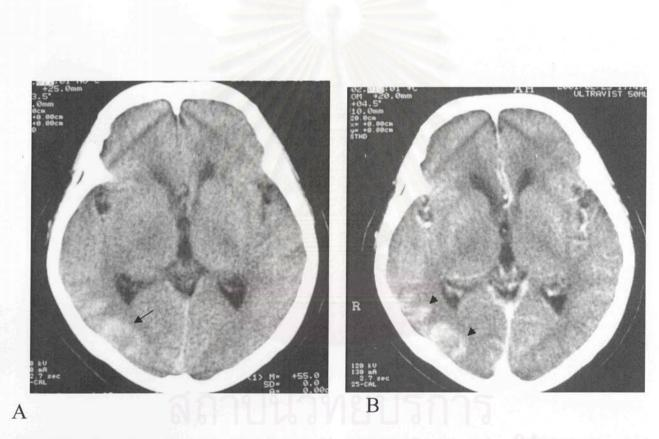

Figure 5.14: Area of hemorrhagic infarct in right temporo-occipital lobe (arrow) is noted on NECT (A) with gyral enhancement (arrow head) demonstrated on CECT (B).

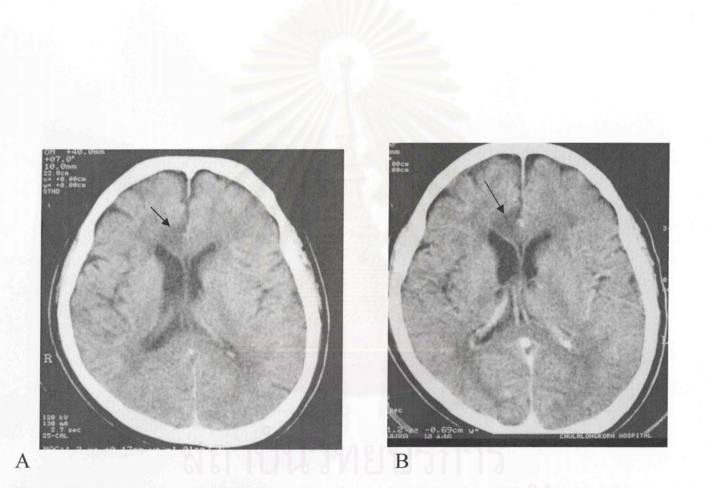

Figure 5.15 : NECT reveals a small area of ischemic infarct (arrow) at medial aspect of right frontal lobe (A) without abnormal enhancement of this area on CECT (B).

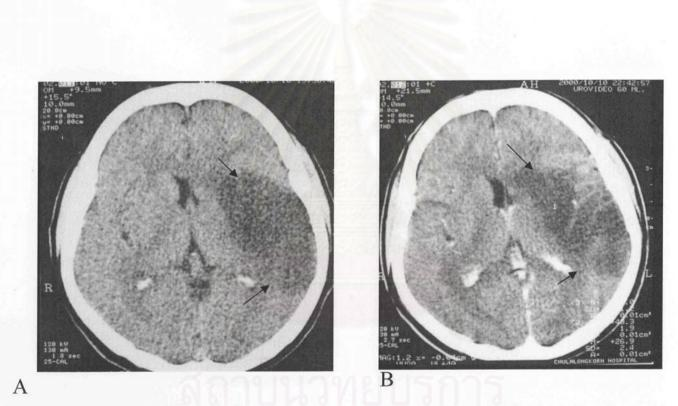

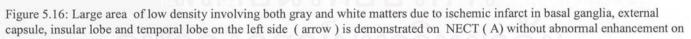

CECT(B).

## **CHAPTER VI**

## **DISCUSSION AND CONCLUSION**

#### 6.1 **Discussion and Conclusion**

Technology assessment includes the evaluation of the safety, effectiveness, efficiency and appropriatness of devices, medical and surgical procedures and pharmaceuticals promoted as improving a patient's condition or quality of life.

As physicians, our primary commitment is to provide excellent care to our individual patients. However, as responsible members of our societies, we want to spend the available funds in the most effective fashion. It is in dicision making by individual physicians about individual patients that the biomedical and economic considerations of clinical practice come together.

Since the resource has been used, the opportunity to use it for another purpose is lost. Therefore, its value in another use, which is no longer possible, is called its "opportunity cost"

Even if a type of medical care can work in an idealized setting, it may not be effective in a real-life setting, perhaps because of side effects of the drug, its cost, or other problems leading to poor compliance.

Stroke is one of the most resource – demanding disease in health care. The cost of illness may be divided into direct and indirect costs. The direct costs for stroke are those generated by diagnosis, treatment and rehabilitation, while the indirect costs are those caused by production loss due to sick leave, early retirement and premature death.

Classically, the diagnosis of stroke has been and remains, primary a clinical one, such as the acute onset of a neurological deficit. For an experienced clinician the patient history and clinical examination soon leads to a probable diagnosis which, in more than 90 percent of cases, is eventually confirmed by the course of the disease.

The primary goals of stroke treatment are to minimize the extent of cell damage in the brain and to improved blood flow, if obstructed.

Recent advances in a number of imaging techniques have allowed more sensitive and specific means for documenting cerebral ischemia. The development of therapies for limiting or reversing cerebral ischemia has provided the impetus for a change in the role of imaging cerebral ischemia.

The purpose of imaging in patient suspected of having a stroke has evolved from primarily documenting the presence of infarction (and distinguishing it from nonischemic causes of a neurologhic deficit) to making the distinction between tissue that is irreversibly injuried (infarcted) and tissue that is reversibly impaired (purely ischemia)

The major techniques in use for the evaluation of hyperacute stroke are computed tomography (CT) and magnetic resonance (MR) imaging. Generally speaking, conventional CT is substantially less sensitive than MR imaging for the detection of hyperacute stroke. In many instances, findings indicating infarction will not be seen clearly until late in the first 24 hours after the onset of ischemia.

CT scan is more available than MRI in emergency department in Thailand. CT scanning is motivated in patients with suspected stroke who, because of advanced age, are not candidates for more active treatment if the onset is unclear.

Access to CT scanning is also necessary for optimal treatment planning. This is particularity important in anticoagulant treatment when intracerebral hemorrhage needs to be ruled out.

Remembering that clinical strokes can be caused by many disease processes, only one of which is infarction. The role of conventional CT in such condition is to rule out mimicking condition such as hypertensive hemorrhage and bleeding related to conditions such as amyloid angiopathy, vascular malformations and tumors. Thus the role of CT in the hyperacute (eg. emergency department) setting is limited. Infact most CT scans in the hyperacute phase of infarction are negative. Thus, the finding of a negative CT in a patient with an acute neurological deficit is highly suggestive of acute infarction. However, a number of findings on nonenhanced CT images can be used to facilitate earlier diagnosis. These findings include decreased attenuation of gray matter structures, tissue swelling and increased attenuation of the thrombosed arteries.

Among the forms of hypoattenuation of gray matter structures that can be seen are blurring of the basal ganglia, decreased attenuation of the insular cortex and blurring of the gray white matter junction caused by cortical cytotoxic edema. Hypoattenuation and blurring of these structures primarily results from ischemia within the territory of middle cerebral artery.

Infarct, it is the combination of cytotoxic and vasogenic edema that gives the typical appearance of the large vessel infarction, that is parenchymal hypoattenuation involving gray and white matter extending to the periphery in a wedge – shaped pattern.

Classic gyral enhancement is seen in 100% of cortical infarcts that are 1 to 2 weeks old, however it can be seen as early as several days post ictus. Other enhancement patterns, including homogeneous and ring enhancement also can be observed.

CT has two disadvantages with regard to diagnosing stroke. It does not provide evidence about the extent of a cerebral infarction until several days following the acute onset. The other disadvantage is that CT cannot clearly image infarction in brain stem because of its proximity to bone tissue. The most important positive feature is that CT can quickly identify hemorrhage.

In addition to dismissing the presence of other conditions, CT provides further essential information. In case of hemorrhage, CT can determine size, position, influence of surrounding tissue, and flow into ventricles. In cases of cerebral infarction, CT may provide clues on the underlying mechanism. Multiple infarctions suggest cardiac embolism while central localization may suggest lacunar infarct.

Contrast agents using for CT imaging include iodinated compounds for intravenous administration. All currently used water soluble contrast media are derivertives of triiodobenzoic acid.

Contrast agent toxicity can be divided into three general categories : 1. idiosyncratic (or anaphylactic), 2. dose dependent or chemotoxic and 3. organ specific. There are various risk factors that have been shown to increase the likelihood that a patient will have idiosyncratic reaction. These include a history of a prior reaction, cardiovascular disease, age greater than sixty years or less than one year, anxiety and a significant allergic or asthmatic history. <sup>(24)</sup>

Concerning chemotoxicity, there is a direct relationship between the osmolarity of the contrast agent and its toxicity. For this reason, nonionic contrast agents are significantly less neurotoxic than ionic agents, whether given intrathecally or intravenously.

The contrast agents have a chemotoxic action in addition to the osmotic damage. The enhancement of brain in the pathologic state depends upon the abnormal permeability of the blood – brain barrier. However, this leakage of a chemotoxic agent into areas of neuronal tissue that may be tenuously surviving can have a potentially deleterious effect on the tissue and thus on the clinical outcome. A retrospective study suggested that patients receiving contrast administration after cerebral infarction may have a worse prognosis.<sup>(4)</sup>

Contrast media are also known to have direct effect on the renal tubules. In patients with a preinfusion serum creatinine of greater than 4.5 or in diabetic patients with abnormal serum creatinine, the risk of nephrotoxicity is ranging from 31% to 87% for 43 gram of iodine.<sup>(25)</sup>

Additional risk factors for kidney damage include multiple myeloma (due to precipitation of proteins in the renal tubules), sepsis, congestive heart failure, small infants, dehydration and concomitant administration of other chemotoxic drugs such as aminoglycoside antibiotics and certain chemotherapeutic agents. In randomized controlled human trials, there have been no substantial differences in nephrotixicity between low and high osmolar contrast media.<sup>(26)</sup>

The nonionic contrast agents have been shown to have a significant lower overall incidence of severe reaction.<sup>(24)</sup> However, using a nonionic agent does not guarantee that a severe reaction will not occur.

In fact, with the advent of widespread low-osmolar contrast media, there has not been a dramatic fall in the reported incidence of contrast media related death.<sup>(24)</sup>

Perhaps the most important management of contrast agent reactions involves their prevention. This involves judicious decision making on the physician's part to ensure that contrast administration will provide additional information necessary for the patient's management and treatment.

Results from this study show that CECT were requested in 20.2% (52/257 cases). Only 9.6 % (5/52 cases) of this group of patients that treatment was guided by result of CECT and cost of CT scan per case that treatment was guided by CECT (cost effectiveness) is about 29,000 Baht. If adverse reaction to contrast media happens, there is additional cost for treatment of allergic reaction to contrast media. In this study, moderate adverse reaction to contrast media developed in one case which was treated by intravenous antihistamine and dexamethasone. The incidence of moderate adverse reaction is about 0.5% - 1% for high osmalarity contrast media and probably one fourth of this incidence for low osmolarity contrast media.<sup>(24)</sup> By using cost of the contrast agents in the sensitivity analysis, the cost of CT scan per case that treatment was guided by CECT (cost effectiveness) will increase up to 31,500 Baht if nonionic contrast media is used instead of ionic contrast media due to awareness of adverse reaction to contrast media. At present time and also in the future, the cost per clinically stroke case whose treatment plan is guided by CECT will increase if we consider about capital cost of CT machine. Nowsaday the price of CT machine increases (about 5 times more than the old one) due to more advance in technology and facility of the machine. The cost per clinically stroke case whose treatment plan is guided by CECT even more increases if both new CT machine and nonionic CM are used. In busy emergency department such as in King Chulalongkorn Memorial Hospital, not only stroke patients that require CT study, other emergency condition such as trauma also needs CT study. The time for scanning will increase if additional enhanced scan is required. This is the additional cost that we need to concern. Two common reasons for requirement of CECT are to exclude other diseases such as tumor, infection, extracerebral collect and to assess size, location of the lesion including visualization of abnormal vessel. In this study, there is no evidence of enhancement in up to 86.5 % of the cases. Only three cases show patterns of enhancement typical for arteriovenous malformation, parenchymal mass and membrane of subdural hematoma.

Requirement of knowledge to diagnose stroke patient is essential in judgment of treatment plan. In this study nearly whole clinicians are  $2^{nd}$  year residents and most of them are neurology resident (63.8 %). The others are internal medicine residents (34.6%) and neurosurgery residents (1.6%). Only NECT were required by neurology resident in 64.8% (133/205 cases). Overall confidence in clinical diagnosis of the residents is rather high (mean 87.5 %)

Abnormal CT findings in ischemic infarction and hypertensive bleedings are different and rather typical for radiologist in diagnosis of these diseases and interobserver reliability in this study is about 0.89 using Kappa statistics. The pattern of disagree interpretation is small area of infarction. The common CT patterns in this study demonstrated by NECT are areas of low density that specific for diminished blood flow in specific vessel or small areas of lacunar infarct in 61.5%, intracerebral hemorrhage in the typical location for hypertensive hemorrhage in 18.3% and no focal lesion in 16.3%.

#### 6.2 <u>Conclusion</u>

In conclusion, only 20.2% of patient with clinical diagnosis of stroke (age more than 45 years old) required CECT for treatment planning by clinicians. In this group of patients (52 cases) only 9.6% that treatment plan was changed.

## 6.3 <u>Recommendations</u>

When reviewing the CT scan of potential stroke patients in aging (more than 45 years old), the radiologist should systematically answer several questions that determine the patient's medical management. Can the cause of the neurological problem be identified on the scan? Are the findings on NECT consistent with an acute infarct as correlate with clinical information? The results from this study reveal that if the imaging findings demonstrated by NECT are area of low density that specific for diminished blood flow in the specific vessels or small areas of lacunar infarct or intracerebral hemorrhage in the typical location for

hypertensive hemorrhage or negative finding, only NECT is necessary for treatment planning. Many neurological disorders can mimic an acute infarct, including tumors, subdural hematomas, hemorrhage from underlying masses or vascular malformations. These diagnoses can often be excluded on NECT that require experience in clinical diagnosis and experience in CT interpretation. However confirmation of these diagnoses need CECT.



# สถาบันวิทยบริการ จุฬาลงกรณ์มหาวิทยาลัย

### REFERENCES

- Patongrag Brown L, Suwanwela N. Emergency CT scans in Chulalongkorn Hospital. <u>The Thai Journal of Radiology</u> 1990 Dec; 7 (2): 29 - 33.
- McClennan BL. Low osmolarity contrast media : premises and promises. <u>Radiology</u> 1987; 162 : 1 - 8.
- Wood LP, Parisi M, Finch IJ. Value of contrast enhanced CT scanning in the non-trauma emergency room patient. <u>Neuroradiology</u> 1990; 32:261-264.
- Kendall BE, Pullicino P. Intravascular contrast injection in ischemic lesions : II. Effect on prognosis. <u>Neuroradiology</u> 1980 : 19 : 241 – 243.
- Cinnamon J, Viroslav AB, Dorey JH. CT and MRI diagnosis of cerebrovascular disease : going beyound the pixels. <u>Seminars in Ultrasound, CT and MRI</u> 1995; 16 (3) : 212 - 236.
- Marks MP. CT in ischemic stroke. <u>Neuroimaging Clinics of North America</u> 1998; 8
   (3): 515 523.
- European Cooperative Acute Stroke Study (ECASS). Intravenous thrombolysis with recombinant tissue plasminogen activator for acute hemispheric stroke. <u>JAMA</u> 1995; 274 : 1017 - 1059.
- National Institute of Neurological Disorders for Stroke rt PA stroke study group. Tissue plasminogen activator for acute ischemic stroke. <u>N Engl J Med</u> 1995; 333 : 1581 - 1587.
- Hunter GJ, Hamberg LM, Ponzo JA, Huang-Hellinger FR, Morris PP, Rabinov J, et al. Assessment of cerebral perfusion and arterial anatomy in hyperacute stroke with three dimensional functional CT : early clinical results. <u>Am J Neuroradiol</u> 1998; 19 : 29 - 37.
- Na DG, Byun HS, Lee KH, Chung CS, Kim EY, Ro DW, et al. Acute occlusion of the middle cerebral artery : early evaluation with triphasic helical CT - preliminary result. <u>Radiology</u> 1998; 207 : 113 - 122.

- Truwit CL, Barkovich AJ, Barkovich AJ, Gean-Marton A, Hibri N, Norman D. Loss of the insular ribbon : another early CT sign of acute middle cerebral artery infarction. <u>Radiology</u> 1990; 176 : 801 - 806.
- Hamberg LM, Hunter GJ, Halpern EF, Hoop B, Gazelle GS, Wolf GL. Quantitative high - resolution measurement of cerebrovascular physiology with slip - ring CT. <u>AJNR</u> 1996; 17:639 - 650.
- Sorensen AG, Copen WA, Leif Ostegaard AM, Buonanno FS, Gonzalez RG, Rordorf G, et al. Hyperacute stroke : simultaneous measurement of relative cerebral blood volume, relative cerebral blood flow and mean tissue transit time. <u>Radiology</u> 1999; 210 : 519 527.
- Gonzalez RG, Schaefer PW, Buonanno FS, Schwamm LH, Budzik RF, Rordorf G, et al. Diffusion - weighted MR imaging : diagnostic accuracy in patients imaged within 6 hours of stroke symptom onset. <u>Radiology</u> 1999; 210 : 155 - 162.
- Tomsick TA, Brott TG, Chambers AA, Fox AJ, Gaskill MF, Lukin RR, et al. Hyperdense middle cerebral artery sign on CT : efficacy in detecting middle cerebral artery thrombosis. <u>AJNR</u> 1990; 11 : 473 - 477.
- Horowitz SH, Zito JL, Donnarumma R, Patel M, Alvir J. Computed tomographic angiographic findings within the first five hours of cerebral infarction. <u>Stroke</u> 1991; 22 : 1245 - 1253.
- von Kummer R, Meyding Lamade U, Forsting M, Rosin L, Rieke K, Hacke W, et al. Sensitivity and prognostic value of early CT in occlusion of the middle cerebral artery trunk. <u>AJNR</u> 1994; 15 : 9 - 15.
- Moulin T, Cattin F, Crepin Leblond T, Tatu L, Chavat D, Piotin, et al. Early CT sign in acute middle cerebral artery infarction : predictive value for subsequent infarct locations and outcome. <u>Neurology</u> 47; 1996: 366-375.
- Reinus WR, Zwemer FL, Jr. Clinical prediction of emergency cranial computed tomography results. <u>Annals of Emergency Medicine</u> 1994; June : 23 (6) : 1271 -1278.

- Bagley LJ. Imaging of neurological emergencies : trauma, hemorrhage and infarction.
   <u>Seminars in Roentgenology</u> 1999 Apr; 34 (2) : 144 159.
- Reinus WR, Zwemer FL, Jr., Fornoft JR. Prospective optimization of patient selection for emergency cranial computed tomography - univariate and multivariate analyses. <u>Investigative Radiology</u> 1996 Feb; 31 : 101 - 108.
- Osborn AG. Diagnostic Neuroradiology. 1<sup>st</sup> edition 1994, <u>Mosby Year Book</u>, page 330 398.
- Zimmerman RA, Gibby WA, Carmody R. Neuroimaging Clinical and Physical Principles. 1<sup>st</sup> edition 2000, <u>Springer – Verlag New York</u>, page 765 - 800.
- Dawson P, Clauss W. Contrast Media in Practice Question and Answer. 2<sup>nd</sup> Edition, 1999. <u>Springer – Verlag Berlin Heidelberg NewYork</u>, page 142.
- Hayman LA, Evans RA, Fahr LM, Hinck VC. Renal consequences of rapid high dose contrast CT. <u>AJR</u> 1980; 134 : 553-555.
- 26. Dachman AH. New contraindication to intravascular iodinated contrast material. <u>Radiology</u> 1995; 197(2) : 545-546.

สถาบันวิทยบริการ จุฬาลงกรณ์มหาวิทยาลัย

# **APPENDICES**

สถาบันวิทยบริการ จุฬาลงกรณ์มหาวิทยาลัย

#### **APPENDIX I**

#### CT ordering form for patient presenting with stroke

Part I Pre CT questionnaire form Patient Name......Sex  $_{1}$   $\square$   $_{M}$   $_{2}$   $_{F}$  Age  $\square$  yrs HN  $\square$  ward..... Onset of symptom DD / HH / MM  $1 \square$  focal neurological deficit Chief complaint  $2 \square$  severe headache  $3 \square$  nausea, vomiting  $4 \square$  alteration of conscious  $5 \square$  other (specify.....) Stroke risk factor  ${}_{1}\Box_{yes} {}_{0}\Box_{No}$  (specify.....) Vital sign: BP...... mm. Hg, PR...../min., RR...../min. : 1 🗌 yes 0 🗌 No Localizing sign What is your preliminary diagnosis? 1 ☐ Ischemic stroke 2□ Hemorrhagic stroke 3 Other (specify) Confidence of your diagnosis 
 0
 50%
 100%

#### Part II post NECT result treatment plan

Please review your treatment plan with additional CT result, how would your plan be now?

- $1 \square$  consult neurosurgery because of hemorrhage
- 2□ appropriate consultation and treatment because CT finding shows disease which is non-stroke.
- $3 \square$  treatment as ischemic stroke

If you choose number 3, which treatment are you going to give the patient

- 3.1  $\Box$  thrombolytics
- $3.2 \square$  surgical decompression
- 3.3  $\square$  close observation
- 3.4 
  anticoagulant
- $3.5 \square$  anti platelet

#### Part III : If CECT is requested

Is a primary purpose for requesting CECT :

 $1 \square$  to confirm diagnosis of stroke?

 $2 \square$  to assess size, location, abnormal vessel, etc?

 $3\square$  to reassure patient or family?

- $4 \square$  to exclude other disease such as tumor, infection, extracerebral collection, etc?
- $5 \square$  to satisfy myself for legal purpose?

Please review your treatment plan with additional CECT result, how would your plan be now ?

1 consult neurosurgery because of hemorrhage

2 □ appropriate consultation and treatment because of non-stroke by CT finding

3 treatment as ischemic stroke

- 3.1 thrombolytics
- $3.2 \square$  surgical decompression
- 3.3 Close observation
- 3.4 anticoagulant
- 3.5 antiplatelet

Your name		Experience	e after	M.D.	graduate	yrs.
1 □ Staff	2 □ Resid	ent I II III				
Specialty 1□	Neurosurgery 2	□ Neurology	3 🗆	other	(specify	)
Date 🔲 🔲 [	YY / MM / DD	Time 🔲 🗖	AM	. PM.		

# **APPENDIX II**

# CT report of patients with clinical diagnosis as stroke

Patient Na	me	•••••	Sex			Age [	□ yrs	HN			ward	
CT finding	<u>s</u> 1	. 🗆 N	Jormal	2.□ Pr	obably no	ormal	3 □	] <sub>Proba</sub>	ibly ab	normal	4□	abnormal
If 3 or 4 is	s chec	ked, g	30 further									
<u>Characteris</u>	stic of	lesion	L									
Density :		1 🗖	Hypodens	se	2	🗆 Is	odense		3 🗆	Hyperd	ense	
		4 🗆	mixed wi	th calc	cification							
		5 🗆	mixed wi	thout	calcificati	ion						
		6 🗆	calcificati	on alo	ne							
Mass effect	t :											
		1 🗆	nonvisua	lized								
		2 🗖	ventricula	ar dist	ortion							
		3 🗆	ventricula	ar disp	lacement							
		4 🗆	effaced s	sulci								
		5 🗆	effaced o	cistern								
Brain swell	ling	1	ab <mark>sent</mark>	2 🗆	Probabl	ly pre	sent		3 🗆	Preser	nt	
Hydrocepha	alus	1	absent	2 🗆	Probabl	ly pre	sent		3 🗆	Preser	nt	
Localizatior	n of le	esion (s	s) if CT f	inding	suggest	ische	mic in	ıfarct				
	1 🗖	area f	fed by ante	erior c	erebral a	rtery						
	2 🗖	area f	fed by mid	ldle ce	rebral art	tery						
	3 🗖	area f	fed by pos	terior	cerebral a	artery						
	4 🗆	area f	fed by pos	terior	circulation	n						
	5 🗖	area s	specific for	lacun	ar infarct	t						
	6 🗆	area s	specific for	water	shed infa	arct						
	7 🗖	area s	specific for	venou	us infarct	JL						
Localization	n of le	esion (	(s) if CT t	finding	g suggest	hem	orrhag	ge				
	1 🗆	intrap	arenchyma					118				
	2 🗆	intrav	entricular									
	3 🗆	subara	achnoid									
	4 🗆	other.	•••••									
Localization	of le	sion (s	s) if CT fi	nding	suggest o	others	•					
1 🗖	Front	al			1	Lt	2 Rt					
2 🗖	Parie	tal			1	Lt	2 Rt					
3 🗖	Temp	oral			1	Lt	2 Rt					

$4 \square$ Occipital 1 Lt 2 Rt	
5 □ Basal ganglia 1 Lt 2 Rt	
$6 \square$ Thalamus 1 Lt 2 Rt	
7 □ Brain stem 1 Lt 2 Rt	
$8 \square$ Cerebellum 1 Lt 2 Rt	
9 $\square$ Other (Specify)	
Number of lesion (s) $1 \square$ single $2 \square$ multiple	
Enhancement 1 Yes 0 No	
If "yes" what type of enhancement it is?	
1 🗖 Homogeneous	
1 nodular 2 Diffuse	
2 Heterogenous	
□ 1 □ Mutiple nodular 2 □ Ring shaped	
3 🗖 Tubular serpiginous 4 🗖 mixed	
Information from abnormal enhancement  confirmed diagnosis of infa	rction
<b>changed diagnosis to other</b>	s.
Radiological Diagnosis	
1 🗖 normal	
2 □ ischemic infarct	
3 □ lacunar infarct	
4 □ watershed infarct	
$5 \square$ venous infarct	
$6 \square$ intracerebral hemorrhage	
$7 \square$ intraventricular hemorrhage	
8 extracerebral hemorrhage (specify	
0	
	)
Radiologist Name	
1 □ Staff 2 □ Resident I II III	
Date T YY/MM/DD Time AM. PM.	

### **APPENDIX III**

## **Informed Consent**



โรงพยาบาลจุฬาลงกรณ์ สภากาชาดไทย หนังสือยินยอมทำการตรวจพิเศษหรือรักษาทางรังสีวิทยา

นาย/นาง/น.ส./ต.ธ./ต.ถ	
หนังสือฉบับนี้เป็นหลักฐานแสดงว่าข้าทเร้า	
ได้ยินยอมด้วยความเต็มใจที่จะรับการตรวจหรือรักษา :          เอกซเรย์พิเสษด้วยการฉีดสารมีบรังสี         เอกซเรย์พิเสษด้วยการฉีดสารมีบรังสี         การตรวจและรักษาทางเวชศาสตร์นิวเคลียร์ โดยการใช้สารกับมันตรังสี         คลื่นสะท้อนในสเรามแม่เหล็ก (xur) รวมรั้งการฉีดสารเพื่อแยกความเของความเข้มในภาพ (Contrast medium)         การตรวจและรักษาทาง Interventional Radiology         การตรวจและรักษาทาง Interventional Radiology         การรักษาด้วยรังสี และ/หรือ เคมีบำบัด ข้าพเจ้าขอรับรองว่าไม่ได้อยู่ระหว่างการตั้งครรภ์ ข้าพเจ้าขอรักษาร่วมทั้งผลแทรกข้อนอันอาจจะเกิดขึ้น ไม่ว่าจะด้วยเหตุผลประก         ของการตรวจหรือรักษา รวมทั้งผลแทรกข้อนอันอาจจะเกิดขึ้น ไม่ว่าจะด้วยเหตุผลประก         จะไม่ฟ้องร้องในผล อันพึงเกิดเป็นผลตรงข้าม อันเป็นเหตุสุภริลัย ซึ่งอาจจะเกิดขึ้นจา         ตรวจหรือการรักษานี้         พชื่อ       ผู้ปาย         เรือ       เมื่อ         เป็น       เมือ         เป็นมารงข้าม       อันเป็นเหตุสุภริลัย ซึ่งอาจจะเกิดขึ้นจา         ของการตรวจหรือรักษา เว่าพาง       เป็นเหตุสุภริลัย         เป็นสะด้วยเหตุแลงเป็นผลตรงข้าม       อันเป็นเหตุสุภริลัย         เป็นจาง       เมืองอาจะเกิดขึ้นจา         เป็นเข้า       เมืองร้องการที่งอาจะเกิดขึ้นจา         เป็น       เป็นของร้องการที่งอาจะเกิดขึ้นจา         เป็น       เป็นเป็นเป็นเป็นเป็นเป็นเป็นเป็นเป็นเป็น	
<ul> <li>เอกซเรย์คอมพิวเตอร์รวมทั้งการใช้สารทีบรังลี</li> <li>การตรวจและรักษาทางเวชศาสตร์นิวเคลียร์ โดยการใช้สารกัมมันตรังมี</li> <li>คลื่นสะท้อนในสนามแม่เหล็ก (MRD รวมรั้งการอีดสารเพื่อแยกความย่าง ของความเข้มในภาพ (Contrast medium)</li> <li>การตรวจและรักษาทาง Interventional Radiology</li> <li>การตรวจและรักษากาง Interventional Radiology</li> <li>การตรวจและรักษากาง Interventional Radiology</li> <li>การตรวจและรักษาทาง Interventional Radiology</li> <li>ทั่งการรักษาด้วยรงว่าไม่ได้อยู่ระหว่างการตั้งครรภ์</li> <li>ข้าพเจ้าขอลัญญาว่า ข้าพเจ้าที่ดีหรือผู้แทนของข้าพเจ้าก็ดี ได้รับทราบร์</li> <li>ของการตรวจหรือรักษา รวมทั้งผลแทรกซ้อนอันอาจจะเกิดขึ้น ไม่ว่าจะด้วยเหตุผลประก</li> <li>จะไม่ฟ้องร้องในผล อันพึงเกิดเป็นผลตรงข้าม อันเป็นเหตุลุภวิลัย ซึ่งอาจจะเกิดขึ้นจา</li> <li>ตรวจหรือการรักษานี้</li> <li>ณรือ</li> <li>ณรือ</li> <li>ณรือ</li> <li>ณรือ</li> <li>ณรือ</li> <li>ณรือ</li> <li>ณรือ</li> </ul>	
<ul> <li>การตรวจและรักษาทางเวชศาสตร์นิวเคลียร์ โดยการใช้สารกัมมันตรัง่</li> <li>คลื่นละท้อนในสนามแม่เหล็ก (MRD รวมทั้งการอีดสารเพื่อแยกความเข่ ของความเข้มในภาพ (Conirus modium)</li> <li>การตรวจและรักษาทาง Interventional Radioty</li> <li>การตรวจหรือรักษา รวมทั้งผลแทรกซ้อนอันอาจจะเกิดขึ้น "ไม่ว่าจะด้วยเหตุผลประก</li> <li>จะไม่ฟ้องร้องในผล อันพึงเกิดเป็นผลตรงข้าม อันเป็นเหตุลุงวิลัย ซึ่งอาจจะเกิดขึ้นจา</li> <li>สร้อ</li> <li>กร้อ</li> <li>กรรงที่ง เป็นเป็นเหตุ กรรงที่ง กรรงที่ง กรรงที่ง กรรงที่ง กรรงที่ง กรรงที่ง</li></ul>	
คลื่นสะท้อนในสนามแม่เหล็ก (MRD รวมทั้งการอีดสารเพื่อแยกความเของความเข้มในภาพ (Conirust medium) การตรวจและรักษาทาง Interventional Radidays การรักษาด้วยรังสี และ/หรือ เคมีบำบัด ข้าพเจ้าขอรับรองว่าไม่ได้อยู่ระหว่างการตั้งครรก์ ข้าพเจ้าขอสัญญาว่า ข้าพเจ้าก็ดีหรือผู้แทนของข้าพเจ้าก็ดี ได้รับทราบงี่ ของการตรวจหรือรักษา รวมทั้งผลแทรกซ้อนอันอาจจะเกิดขึ้น ไม่ว่าจะด้วยเหตุผลประก จะไม่ฟ้องร้องในผล อันพึงเกิดเป็นผลตรงข้าม อันเป็นเหตุลุภวิลัย ซึ่งอาจจะเกิดขึ้นจา ตรวจหรือการรักษานี้ ณชื่อ ผู้ปาย ลงรื่อ ผู้ปาย เมรือ มชื่อ พยาน เจ้าอิ เมรีอ เ	
ของความเข้มในภาพ (Conirust medium)	ลี
การตรวจและรักษาทาง Interventional Radiology การรักษาด้วยรังสี และ/หรือ เคมีบำบัด ข้าพเจ้าขอรับรองว่าไม่ได้อยู่ระหว่างการตั้งครรภ์ ข้าพเจ้าขอสัญญาว่า ข้าพเจ้าก็ดีหรือผู้แทนของข้าพเจ้าก็ดี ได้รับทราบง่ ของการตรวจหรือรักษา รวมทั้งผลแทรกซ้อนอันอาจจะเกิดขึ้น ไม่ว่าจะด้วยเหตุผลประก จะไม่ฟ้องร้องในผล อันพึงเกิดเป็นผลตรงข้าม อันเป็นเหตุลุดวิลัย ซึ่งอาจจะเกิดขึ้นจา ตรวจหรือการรักษานี้ ลงชื่อ ผู้ปาย ลงชื่อ ผู้ปาย งรือ มชื่อ พยาน ลงชื่อ พยาน ม มีนี้นี้อาจา พยาน ลงชื่อ พยาน ลงชื่อ พยาน ลงชื่อ พยาน ลงชื่อ พยาน ลงชื่อ พยาน ลงชื่อ พยาน มานี้น่าง มีนี้นาง มีนี้นองชื่อ พยาน มานี้น่าง มีนี้น่าง พยาน มานี้น่าง มีนี้อาจา พยาน มานี้น่าง มีนี้น่าง มีนี้อาจา มีนั้น มีนี้น่าง มีนี้น่าง มีนี้บาน มานี้น่าง มีนี้นี้อาจา มานี้น่าง มีนี้น่าง มีนี้อาจา มานี้น่างานี้น่าง มานี้น่าง มานี้น่าง มานี้น่าง มีนี้บ่าง มานี้อาจา มานี้น่าง มานี้อาจา มีนี้น่าง มีนี้อาจา มานี้น่างานี้น่าง มานี้อาจา มีนี้อาจางนี้นี้อาจา มานี้น่าง มานี้อาจา มีนี้น่างานี้อาจางนี้อาจางนี้น่าง มีนี้อาจางนี้น่าง มานี้อาจางนี้อาจางนี้อาจางนี้น่างานี้น่างนี้อาจางนี้อาจางนี้อาจางนี้อาจางนี้อาจางนี้อาจางนี้น่างนี้อาจางนี้อาจางนี้บ่างนี้อาจางนี้อาจานี้อาจางนี้อาจาางนี้อาจางนี้อาจางนี้อาจางนี้อาจางนี้อาจางนี้อาจางนี้อาจางนี้อาจาง	ต่าง
การรักษาด้วยรังสี และ/หรือ เคมีบำบัด ข้าพเจ้าขอรับรองว่าไม่ได้อยู่ระหว่างการตั้งครรภ์ ข้าพเจ้าขอสัญญาว่า ข้าพเจ้าก็ดีหรือผู้แทนของข้าพเจ้าก็ดี ได้รับทราบข้ ของการตรวจหรือรักษา รวมทั้งผลแทรกข้อนอันอาจจะเกิดขึ้น ไม่ว่าจะด้วยเหตุผลประก จะไม่ฟ้องร้องในผล อันพึงเกิดเป็นผลตรงข้าม อันเป็นเหตุลุภวิลัย ซึ่งอาจจะเกิดขึ้นจา ตรวจหรือการรักษานี้ ลงชื่อ ผู้ปาย ลงรื่อ ผู้ป่าย ( ) หรือ	
ข้าพเจ้าขอรับรองว่าไม่ได้อยู่ระหว่างการตั้งครรภ์ ข้าพเจ้าขอลัญญาว่า ข้าพเจ้าก็ดีหรือผู้แทนของข้าพเจ้าก็ดี ได้รับทราบข้ ของการตรวจหรือรักษา รวมทั้งผลแทรกข้อนอันอาจจะเกิดขึ้น ไม่ว่าจะด้วยเหตุผลประก จะไม่ฟ้องร้องในผล อันพึงเกิดเป็นผลตรงข้าม อันเป็นเหตุลุลวิลัย ซึ่งอาจจะเกิดขึ้นจา ตรวจหรือการรักษานี้ ลงชื่อผู้ป่าย ลงรื่อผู้ป่ หรือผู้ป่าย ลงรื่อผู้ป่ หรือผู้ป่าย ลงรื่อผู้ป่ หรือผู้ป่าย ลงรื่อผู้ป่ หรือผู้ป่าย ลงรื่อผู้ป่	
ข้าพเจ้าขอสัญญาว่า ข้าพเจ้าก็ดีหรือผู้แทนของข้าพเจ้าก็ดี ได้รับทราบข้ ของการตรวจหรือรักษา รวมทั้งผลแทรกข้อนอันอาจจะเกิดขึ้น ไม่ว่าจะด้วยเหตุผลประก จะไม่ฟ้องร้องในผล อันพึงเกิดเป็นผลตรงข้าม อันเป็นเหตุลุดวิสัย ซึ่งอาจจะเกิดขึ้นจา ตรวจหรือการรักษานี้ ลงชื่อผู้ป่าย ดงรื่อผู้ป่ หรือ เชื่อพยาน ดงรื่อพยาน ดงรื่อพยาน ()	
ข้าพเจ้าขอสัญญาว่า ข้าพเจ้าก็ดีหรือผู้แทนของข้าพเจ้าก็ดี ได้รับทราบข้ ของการตรวจหรือรักษา รวมทั้งผลแทรกข้อนอันอาจจะเกิดขึ้น ไม่ว่าจะด้วยเหตุผลประก จะไม่ฟ้องร้องในผล อันพึงเกิดเป็นผลตรงข้าม อันเป็นเหตุลุดวิสัย ซึ่งอาจจะเกิดขึ้นจา ตรวจหรือการรักษานี้ ลงชื่อผู้ป่าย ลงรื่อผู้ป่ หรือผู้ป่าย ลงรื่อผู้ป่ หรือผู้ป่าย ลงรื่อผู้ป่ หรือผู้ป่าย ลงรื่อผู้ป่ หรือผู้ป่าย ลงรื่อผู้ป่	
ตรวจหรือการรักษานี้ ลงชื่อ	ารใด
หรือ เงชื่อพยาน ดงชื่อพเ ( )	
หรือ 	กครอง
หชื่อพยาน ลงรื่อพเ ( ) ( )	
( )	
( )) ) ) ) ) ) ) ) ) ) ) ) ) ) ) ) ) )	บาน
01 ( <sup>6</sup> 01) 11 d	
7H	
	47)

## **APPENDIX IV**

# Detail of Unit Cost of Nonenhanced CT (NECT)

## 1. Capital cost including

1.1 CT machine including maintenance / case

=	1,158	Baht
	-	

1.2 Automatic Film Processor including maintenance / case

				-	48	Baht
	1.3	X-ra	y tube / case	=	450	Baht
			Total capital cost	=	1,656	Baht
2.	Labo	r cos	t including			
		2.1	Radiologist / case	= (	63	Baht
		2.2	Technician / case		109	Baht
		2.3	Clerk / case		63	Baht
		2.4	Worker / case	6 <u>4</u> 40	47	Baht
			Total labor cost	=	282	Baht
3.	Mate	rial c	ost including			
		3.1	Film / case	=	25	Baht
		3.2	Developer / case	=	8	Baht
		3.3	Envelope / case	(j	5	Baht
			Total material cost		38	Baht*

\* Electricity and water supplying x-ray tube are not included

## **APPENDIX V**

# **Detail of Unit Cost of Contrast Enhanced CT (CECT)**

## 1. Capital cost including

1.1 CT machine including maintenance / case

= 1,158	Baht
---------	------

1.2 Automatic Film Processor including maintenance / case

				=	48	Baht
	1.3	X-ra	y tube / case	_	900	Baht
			Total capital cost	= 2	2,106	Baht
2.	Labo	or cost	tincluding		,	
	Luo			132	196	Daht
		2.1	Radiologist / case	140	186	Baht
		2.2	Technician / case	=	110	Baht
		2.3	Clerk / case	<u>≦</u> (2(3))	64	Baht
		2.4	Worker / case	<u> </u>	48	Baht
			Total labor cost	=	408	Baht
3.	Mate	erial c	ost including			
		3.1	Film / case	=	50	Baht
		3.2	Developer / case	<b>Ē</b> 1/	16	Baht
		3.3	Envelope / case	= -	5	Baht
		3.4	Syringe & needle / ca	se =	22	Baht
	*	3.5	Contrast Media (ionic	compo	und)	= 177 Baht
			Total material cost	=	270	Baht**
	*	Cont	trast Media (nonionic c	ompour	nd) = 4	17 Baht
			Total material cost	=	510	Baht**

\*\* Electricity and water supplying x-ray tube are not included

#### APPENDIX VI

# Detail of interobserver reliability evaluation for CT interpretation

# using Kappa Statistics

#### Crosstabs

#### Case Processing Summary

	Cases							
	Valid		Missing		Total			
	N	Percent	Ν	Percent	Ν	Percent		
CTDX * CONFIRM	51	100.0%	0	.0%	51	100.0%		

#### CTDX \* CONFIRM Crosstabulation

Count

		1	2	3	6	Total
CTDX	1	8	1	1		10
	2	1	20	~~~~~		21
	3	1	107074101010	11		12
	6				8	8
Total		10	21	12	8	51

#### Symmetric Measures

	Value	Asymp. Std. Error <sup>a</sup>	Approx. T <sup>b</sup>	Approx. Sig.
Measure of Agreement Kappa	.890	.053	10.594	.000
N of Valid Cases	51	and the second second	A State of the	

a. Not assuming the null hypothesis.

b. Using the asymptotic standard error assuming the null hypothesis.

# VITAE

Miss Sukalaya Lerdlum was born on 17 March 1956 in Bangkok, Thailand. She graduated from Faculty of Medicine, Chulalongkorn University and earned the degree of Bachelor of Science (B.Sc) in 1977, Doctor of Medicine in 1979. She completed her residency training program in General Radiology from King Chulalongkorn Memorial Hospital and obtained the Thai Board of General Radiology from Thai Medical Council in 1985.

She has been admitted in the Master Degree Program of Health Development in Faculty of Medicine, Chulalongkorn University since June 1999, granted by Faculty of Medicine, Chulalongkorn University. Currently, she is Assistant Professor in Department of Radiology, Faculty of Medicine, Chulalongkorn University and also Head of Diagnostic Division in Department of Radiology, King Chulalongkorn Memorial Hospital.

